Soft palate, nasal side, detail (image)

Multi-rowed columnar
epithelium with cilia

Mixed seromucinous cells



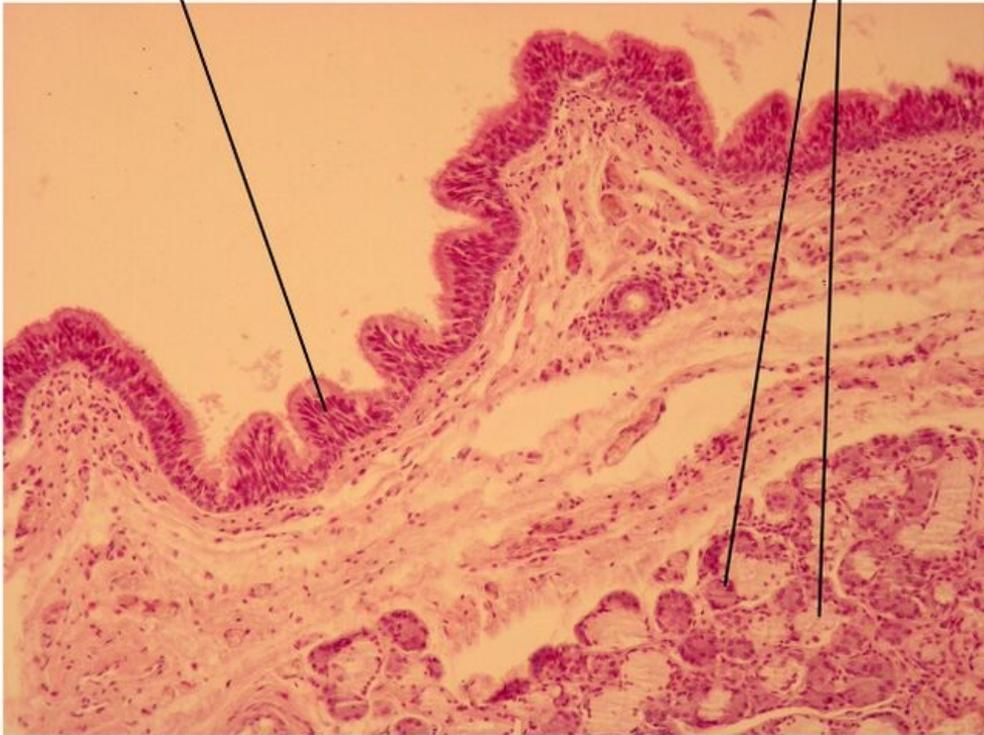

Soft palate (palatum molle) - nasal side, H&E stain

Close-up of the nasal side of the soft palate