

Scissor Bite

English: *Scissor bite*



Is a rather rare orthodontic anomaly, where the palatal surface of the upper molars rest laterally from the buccal surface of the mandibular molars.

Links

Related articles

- [Classification of Orthodontic Anomalies](#)

Bibliography



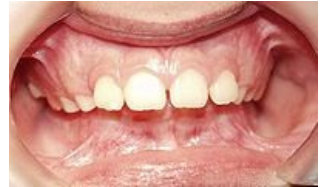

Scissor Bite