

Pterygium colli

Pterygium colli (congenital fold of the neck) occurs in *some syndromes*:

Turner syndrome

- in women, karyotype **45,X**
- pterygia, infantilismus, cubiti valgi, ovarial agenesis
- endocrinological treatment + surgical correction of pterygium (Z-plastic)

Ullrich-Noonan syndrome

- sex-chromatin positive Turner syndrome
- conditioned by mutation of the PTPN11 gene, AD heritability, women and men
- manifestations and treatment identical to Turner's syndrome



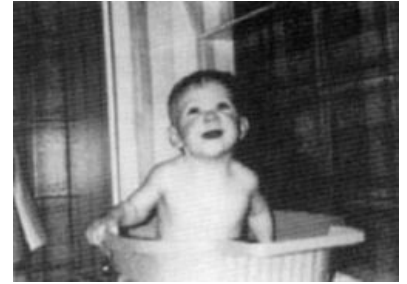

Pterygium colli in a child with Turner syndrome

Links

Related Articles

- Congenital deformities of the neck
- Acquired neck deformities (plastic surgery)
- Turner Syndrome
- X chromosome
- Autosomal Disorders

References

- MĚŠŤÁK, Jan. *Úvod do plastické chirurgie*. 1. edition. Charles University - Karolinum publisher, 2005. 125 pp. ISBN 80-246-1150-3.