

# Paron space

The *Paron space* is between the m. *pronator quadratus* and the tendons of the m. *flexor digitorum profundus*. Distal then passes into the *canalis carpi*. The whole space is filled with loose connective tissue and because of this there is a rapid spread of inflammation.

## Links

### External links

► Paronův prostor – Youtube® (<https://www.youtube.com/watch?v=bv7XqiGuMIM&wide>)

### Source

- HOLEK, Martin. *Anatomie končetin pro zimní pitevnu [elektronický zdroj] : (neprodejná skripta pro studenty prvního ročníku 3. LF UK)*. 1. edition. Praha : Univerzita Karlova, 3. Lékařská fakulta, 2009. ISBN 978-80-254-3223-5.



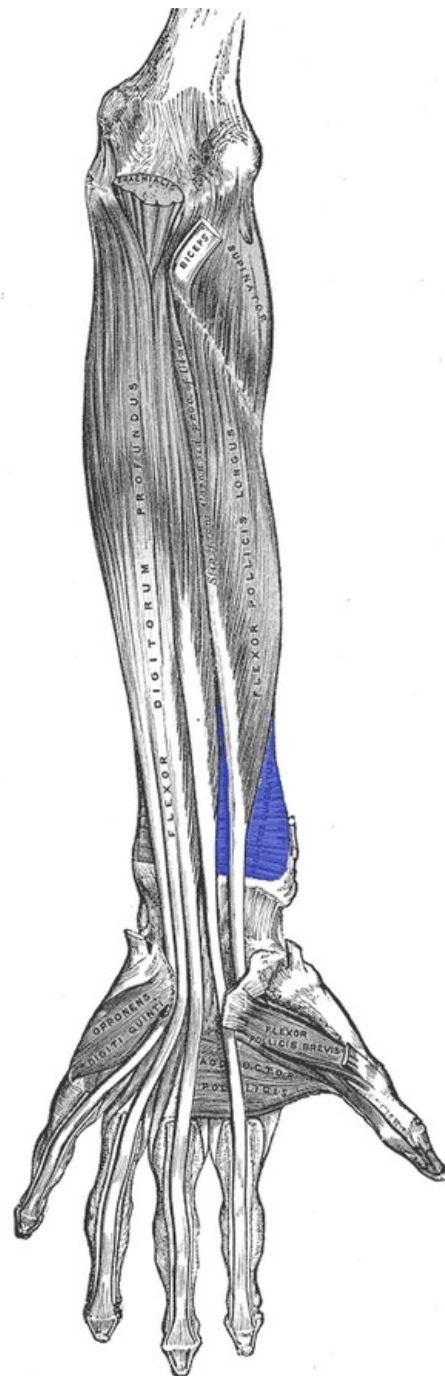

Pronator-quadratus