

Panniculitis

A group of inflammatory and non-inflammatory changes of the subcutaneous tissue consisting of connective tissue and fat, while we can see reddening of the skin in the affected area. Any pain will increase when trying to wrinkle.

Links

Sources

- CHROBÁK, Ladislav. *Propedeutika vnitřního lékařství*. 2. edition. GRADA Publishing, 2007. 244 pp. ISBN 978-80-247-1309-0.



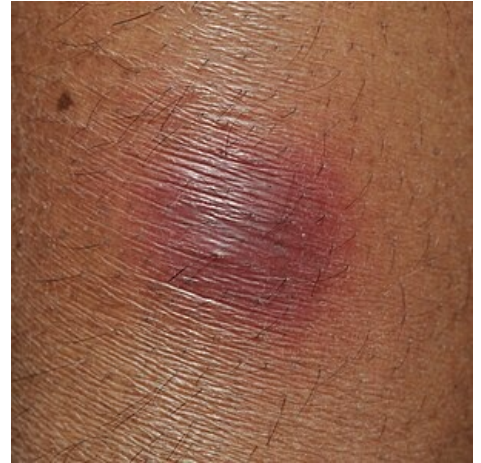

Erythema nodosum