

# Musculus supraspinatus

**Beginning:** *fossa supraspinata scapulae.*

**Tendon:** *tuberculum majus humeri.*

**Innervation:** *nervus suprascapularis (C5).*

**Function:** external rotation of the limb, auxiliary muscle in abduction of the arm.

**Vascular supply:** *a. suprascapularis*

## References

- ČIHÁK, Radomír a Miloš GRIM. *Anatomie*. 2., uprav. a dopl vydání. Praha : Grada Publishing, 2002. 470 s. sv. 1. ISBN 80-7169-970-5.



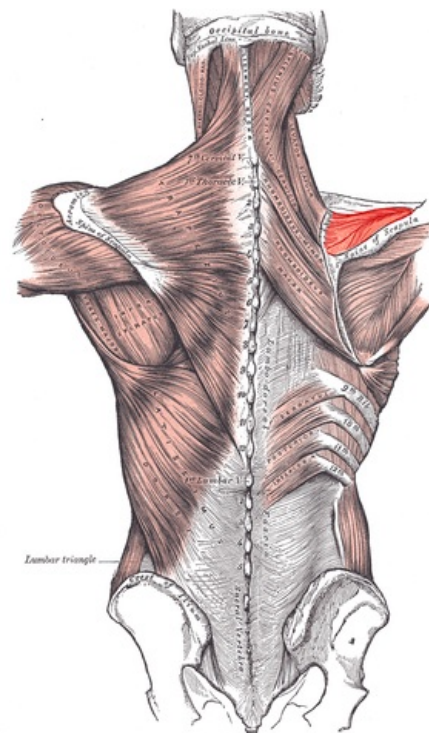

Posterior view of muscles connecting the upper extremity to the vertebral column.