

Musculus supinator

Beginning:

- *epicondylus lateralis humeri*;
- *ligamentum collaterale radiale*;
- *ligamentum anulare radii*;
- part of the ulna.

Tendon: anterior surface of *radius* (proximal and lateral to *tuberositas pronatoria*).

Innervation: *nervus radialis (ramus profundus)*.

Function: supination of the forearm.

References

- ČIHÁK, Radomír. *Anatomie 1*. 2. vydání. Praha : Grada, 2001. 497 s. ISBN 80-7169-970-5.



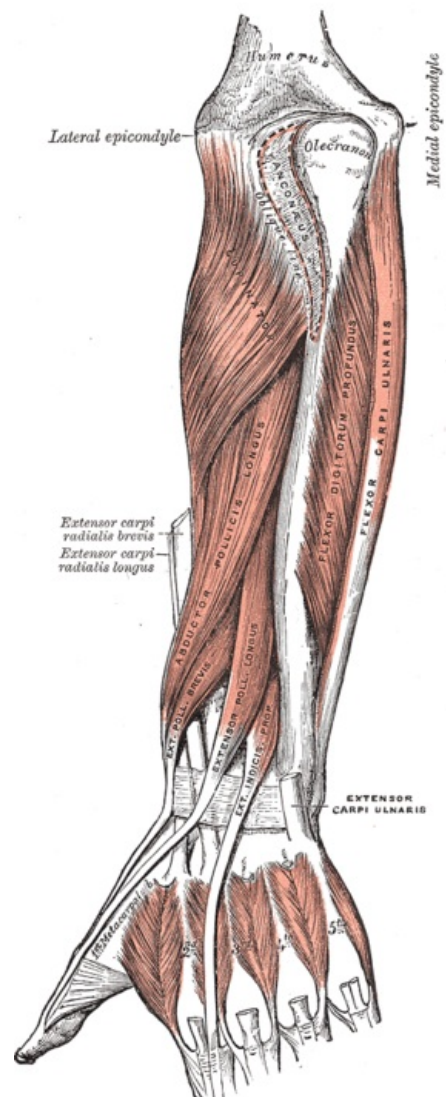

Musculus supinator.