

# Musculus pronator teres

## Beginning:

- *caput humerale: Epicondylus medialis.*
- *caput ulnare: Processus coronoideus ulnae.*

**Tendon:** Outer margin of the radius.

**Innervation:** *Nervus medianus.*

**Function:** Pronation of the forearm.

## References

- ČIHÁK, Radomír. *Anatomie 1.* 3.. vydání. Praha : Grada, 2011. 552 s. s. 436. ISBN 978-80-247-3817-8.



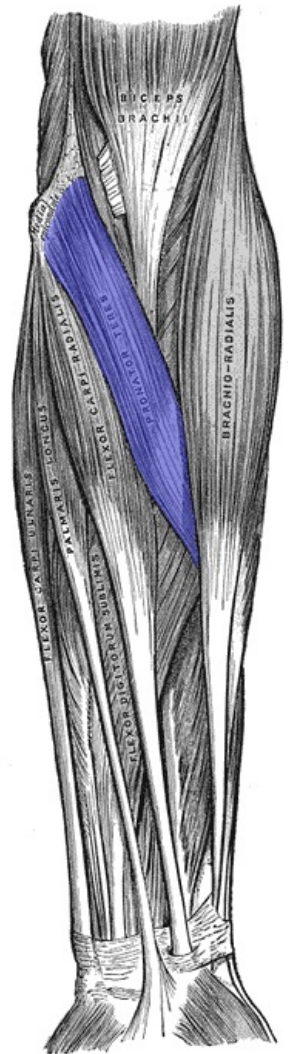

Musculus pronator teres.