

Musculus gluteus medius

Origin: iliac crest (between *linea glutea posterior* and *anterior*) to *crista iliaca*

Insertion: *trochanter major femoris*

Inervation: *n. gluteus superior* (z L₄–S₁)

Function: internal rotation (anterior pedicle), external rotation (posterior pedicle), abduction (medial pedicle) at the hip joint

Links

Related articles

- Plexus sacralis
- Musculus gluteus maximus
- Musculus gluteus minimus

References

- ČIHÁK, Radomír – GRIM, Miloš. *Anatomie*. 2., uprav. a dopl edition. Grada Publishing, 2002. 470 pp. vol. 1. ISBN 80-7169-970-5.
- VIGUÉ, Jordi. *Atlas lidského těla*. 3. edition. Rebo, 2007. ISBN 978-80-7234-881-7.



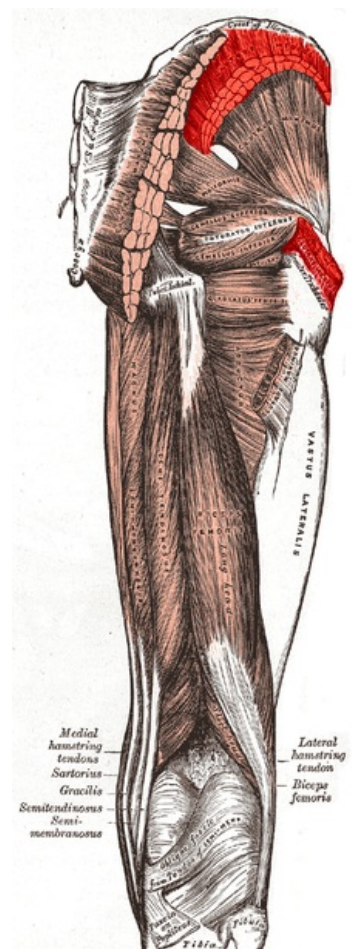

gluteus medius muscle