

Musculus flexor carpi ulnaris

Beginning: *caput humerale* - *caput commune ulnare* (*epicondylus medialis humeri*) of the forearm muscles.

caput ulnare - *olecranon ulnae*

Extension: *os pisiforme* (continues as lig. pisohamatum on *hamulus ossis hamati* and lig. pisometacarpale at the base of the 5th metacarpus).

Innervation: *nervus ulnaris* (C8-Th1).

Functions: wrist flexion, ulnar hand dorsiflexion

References

- ČIHÁK, Radomír a Miloš GRIM. *Anatomie*. 2., uprav. a dopl vydání. Praha : Grada Publishing, 2002. 470 s. sv. 1. ISBN 80-7169-970-5.



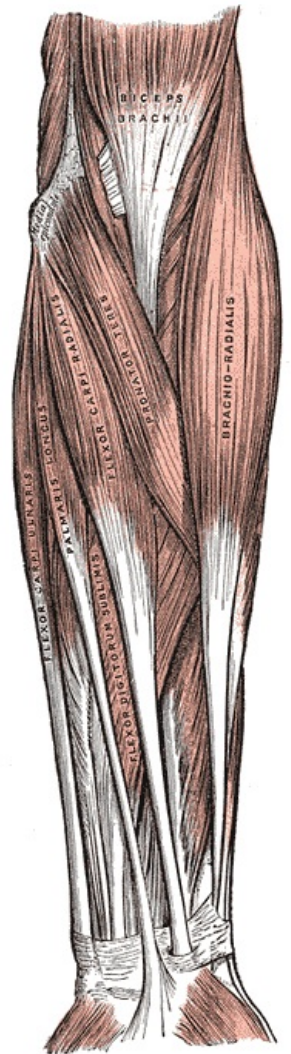

Superficial muscles of front of forearm.