

# Musculus flexor carpi radialis

**Beginning:** *epicondylus medialis*

**Tendril:** bases of 2nd and 3rd *metacarpus*.

**Innervation:** *nervus medianus*.

**Function:**

- Flexion of the wrist;
- radial duction;
- auxiliary flexion of the elbow joint.

## References

- ČIHÁK, Radomír. *Anatomie 1*. 2. vydání. Praha : Grada, 2001. 497 s. ISBN 80-7169-970-5.



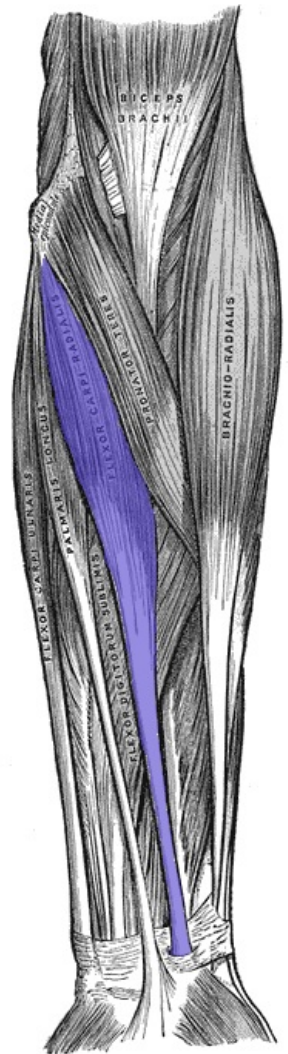

Musculus flexor carpi radialis.