

# Musculus extensor indicis

**Beginning:** the back of the *ulna*.

**Limb:** aponeurosis of the index finger (mostly distal article).

**Innervation:** *nervus radialis (ramus profundus)*.

**Function:** extense of the 2nd finger.

## References

- ČIHÁK, Radomír. *Anatomie 1*. 2. vydání. Praha : Grada, 2001. 497 s. ISBN 80-7169-970-5.



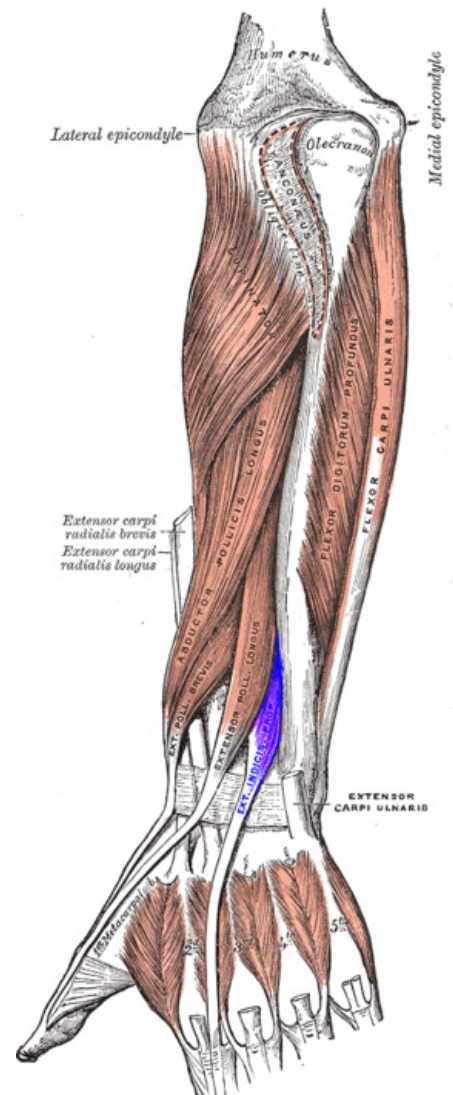

Posterior surface of the forearm. Deep muscles. Extensor indicis muscle is labeled in purple.