

Musculus extensor digitorum

Beginning: *epicondylus lateralis humeri*.

Tendon: medial and distal segments of 2nd-5th toes.

Innervation: *nervus radialis (ramus profundus)*.

Function:

- Extension of the fingers;
- auxiliary extension of the wrist.

References

- ČIHÁK, Radomír. *Anatomie 1*. 2. vydání. Praha : Grada, 2001. 497 s. ISBN 80-7169-970-5.



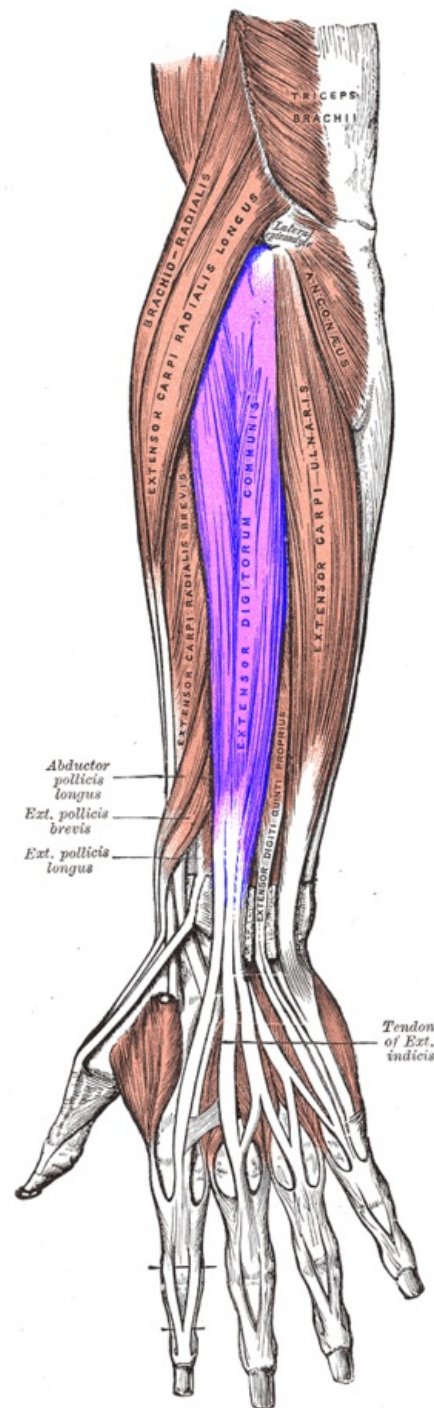

Posterior surface of the forearm. Superficial muscles. Extensor digitorum muscle labeled in purple.