

Musculus extensor carpi radialis longus

Beginning: *crista supracondylaris lateralis humeri.*

Tendon: base of 2nd *metacarpus*.

Innervation: *nervus radialis (ramus superficialis).*

Function: extensor and radial duction of the wrist.

References

- ČIHÁK, Radomír. *Anatomie 1*. 2. vydání. Praha : Grada, 2001. 497 s. ISBN 80-7169-970-5.

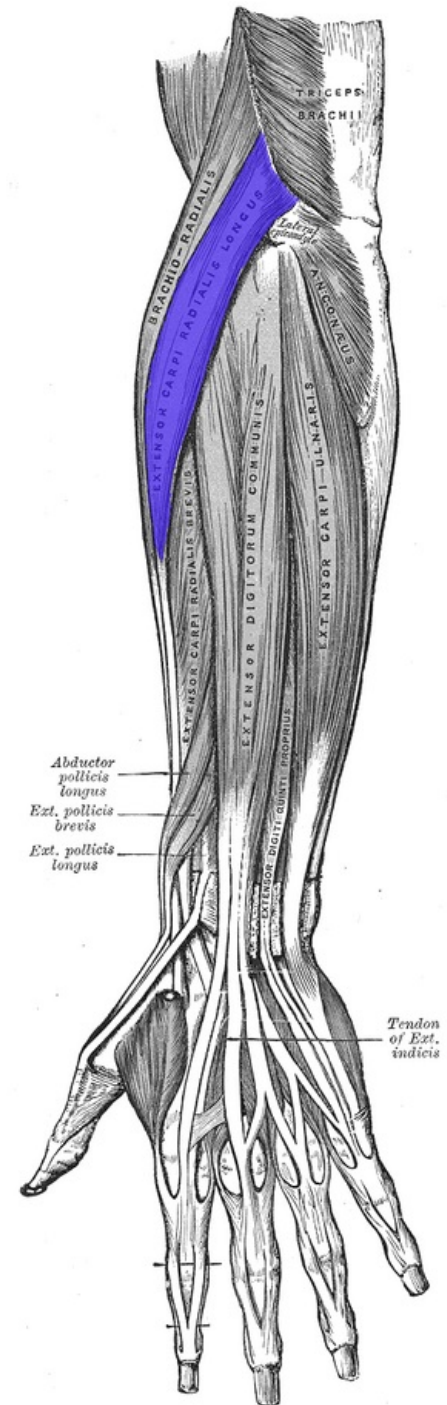

Image of the Extensor Carpi Radialis Longus muscle.