

Musculus extensor carpi radialis brevis

Beginning:

- *epicondylus lateralis humeri*;
- *ligamentum collaterale radiale*;
- *ligamentum anulare radii*.

Tendon: base of 3rd *metacarpus*.

Innervation: *nervus radialis (ramus profundus)*.

Function: extension and radial duction of the wrist.

References

- ČIHÁK, Radomír. *Anatomie 1*. 2. vydání. Praha : Grada, 2001. 497 s. ISBN 80-7169-970-5.

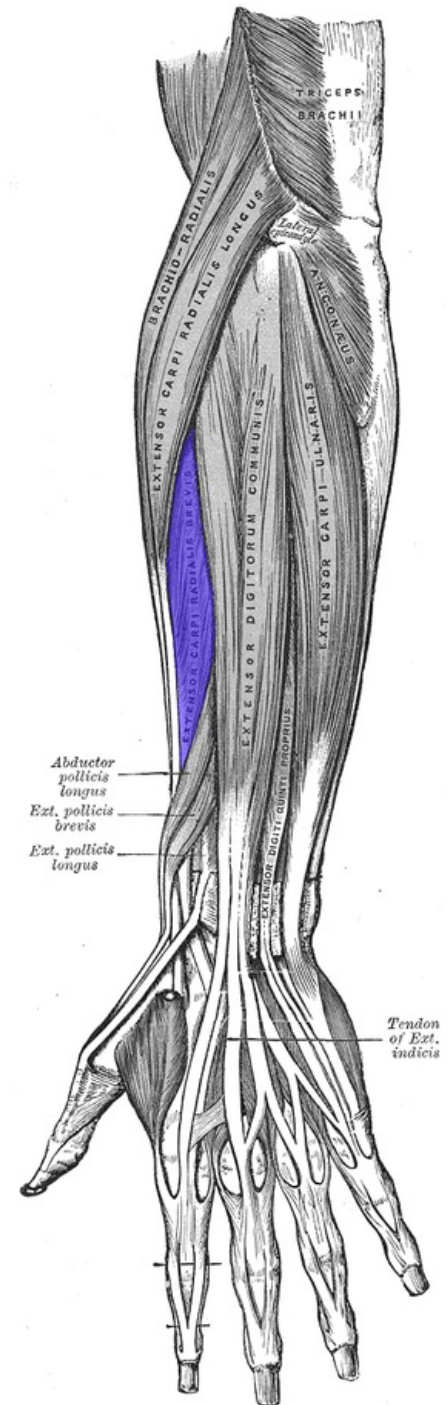

Image of the Extensor Carpi Radialis Brevis muscle.