

Musculus brachioradialis

Beginning:

- *crista supracondylaris lateralis humeri*;
- *septum intermusculare brachii laterale*.

Tendril: processus styloideus radii (Crista suprastyloidea).

Innervation: *nervus radialis (ramus superficialis)*.

Function: supination of the forearm, force flexion at the elbow joint.

References

- ČIHÁK, Radomír. *Anatomie 1*. 2. vydání. Praha : Grada, 2001. 497 s. ISBN 80-7169-970-5.



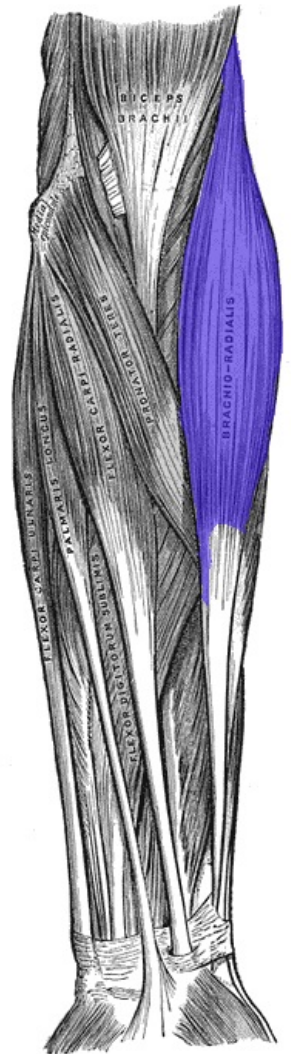

Musculus brachioradialis.