

# Musculus abductor digiti minimi (foot)

One of the muscles of the lower limb.

**Origin:** outer edge of tuber calcanei and plantar aponeurosis

**Insertion:** base of the proximal articular surface of the little finger

**Innervation:** n. plantaris lateralis (branch from nervus tibialis) (S1-S2)

**Function:** abduction and slight flexion in the metatarsophalangeal joint of the 5th toe

## References

- ČIHÁK, Radomír. *Anatomie 1*. 2. vydání. Praha : Grada, 2001. 497 s. ISBN 80-7169-970-5.
- VIGUÉ, Jordi. *Atlas lidského těla*. 3. vydání. Čestlice : Rebo, 2007. ISBN 978-80-7234-881-7.



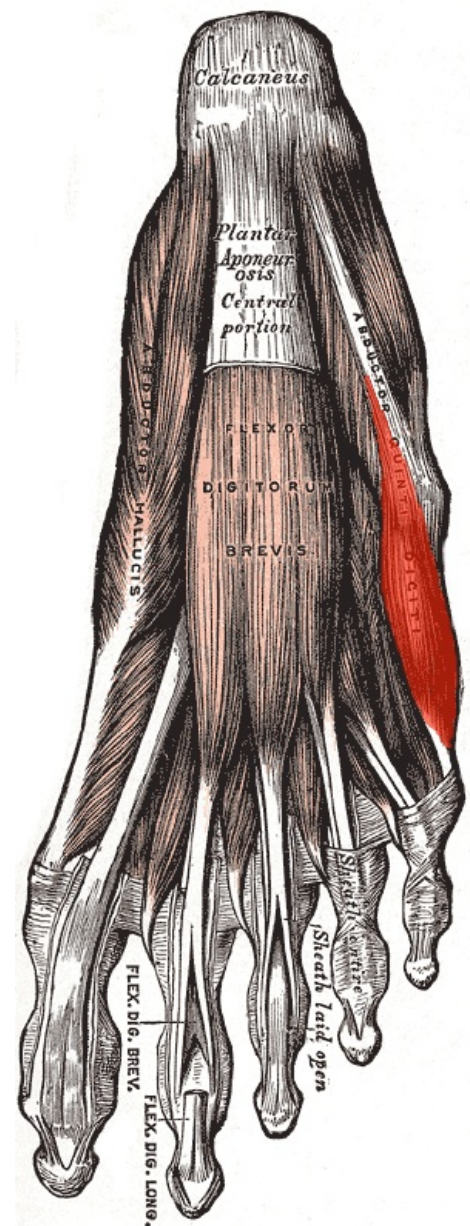

musculus abductor digiti minimi