

# Maxillary artery and its branches

## Under construction / Forgotten

This article was marked by its author as *Under construction*, but the last edit is older than 30 days. If you want to edit this page, please try to contact its author first (you will find him in the history ([https://www.wikilectures.eu/index.php?title=Maxillary\\_artery\\_and\\_its\\_branches&action=history](https://www.wikilectures.eu/index.php?title=Maxillary_artery_and_its_branches&action=history))). Watch the page as well. If the author will not continue in work, remove the template {{Under construction}} and the page.

Last update: Monday, 16 Mar 2015 at 11.18 pm.

## Parts of maxillary artery

- Mandibular
- Pterygoid
- Pterygopalatine

## BRANCHES OF MAXILLARY ARTERY

### Mandibular part

- Deep auricular artery
- Anterior tympanic artery
- Mandibular artery
- Middle meningeal artery
- Accessory meningeal artery



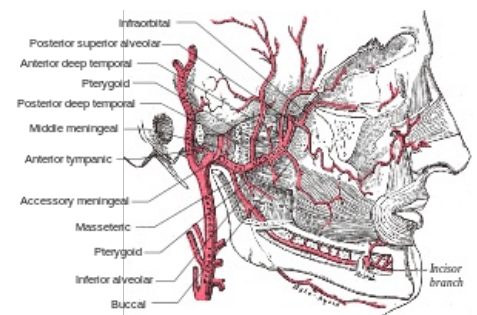

Maxillary artery

### Pterygoid part

- Posterior deep temporal artery
- Lateral pterygoid artery
- Anterior deep temporal artery
- Medial pterygoid artery
- Buccinator artery

### Pterygopalatine part

- Descending palatine artery
- Posterior superior alveolar artery
- Infraorbital artery
- Sphenopalatine artery