# Funiculus spermaticus (SFLT)



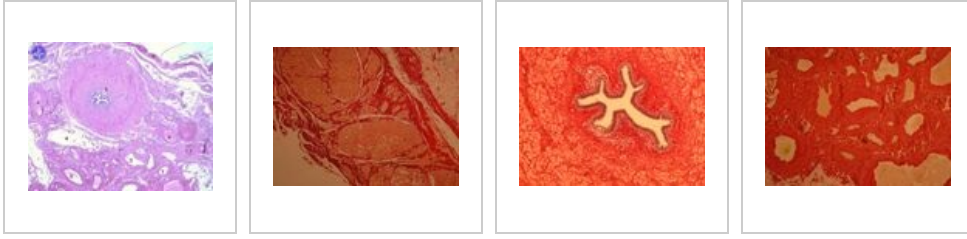

## Male reproductive system

- Testis (SFLT)
- Funiculus spermaticus (SFLT)
- Ductus deferens (SFLT)
- Vesicula seminalis (SFLT)

## Links

- Histological atlas (3. LF UK)