

# File:Z10-1 fibroepithelial polyp 20x .jpg



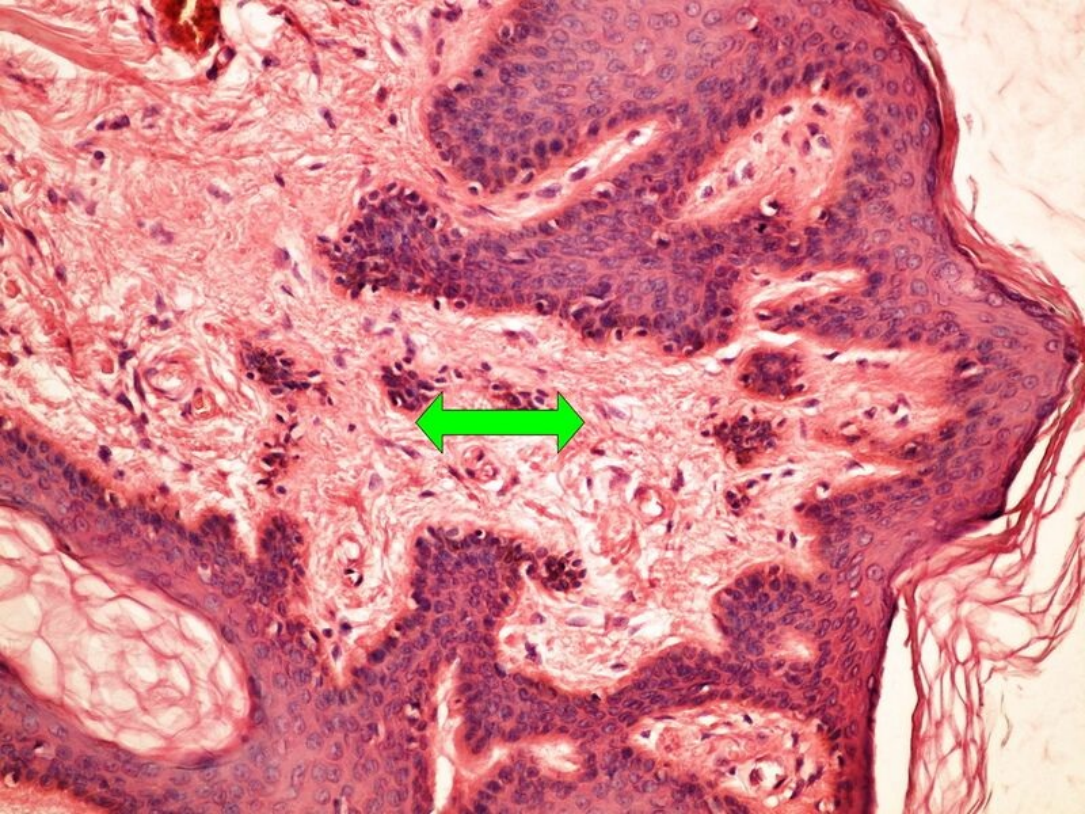

Size of this preview: 800 × 600 pixels.

Original file (1,280 × 960 pixels, file size: 308 KB, MIME type: image/jpeg)

 [Open in Media Viewer](#) 

## Summary

### Description

Fibroepithelial polyp 20x

### Author

Patologie3LF

### Source

[https://www.wikiskripta.eu/index.php?curid=48313#/media/Soubor:Z10-1\\_fibroepithelial\\_polyp\\_fibroepitelialni\\_polyp\\_20x\\_oznaceno.jpg](https://www.wikiskripta.eu/index.php?curid=48313#/media/Soubor:Z10-1_fibroepithelial_polyp_fibroepitelialni_polyp_20x_oznaceno.jpg)

### Date

2023-05-29

## File history

Click on a date/time to view the file as it appeared at that time.

	Date/Time	Thumbnail	Dimensions	User	Comment
current	19:20, 29 May 2023		1,280 × 960 (308 KB)	Vali.kolarova (talk   contribs)	{{File  description = Fibroepithelial polyp 20x  author = Patologie3LF  source = <a href="https://www.wikiskripta.eu/index.php?curid=48313#/media/Soubor:Z10-1_fibroepithelial_polyp_fibroepitelialni_polyp_20x_oznaceno.jpg">https://www.wikiskripta.eu/index.php?curid=48313#/media/Soubor:Z10-1_fibroepithelial_polyp_fibroepitelialni_polyp_20x_oznaceno.jpg</a>  date = 2023-05-29 }}

You cannot overwrite this file.

## File usage

The following page uses this file:

- Module GFPP - Practice no. 11

## Metadata

This file contains additional information, probably added from the digital camera or scanner used to create or digitize it.

If the file has been modified from its original state, some details may not fully reflect the modified file.

