

File:Screen Shot 2565-05-13 at 19.53.11.png



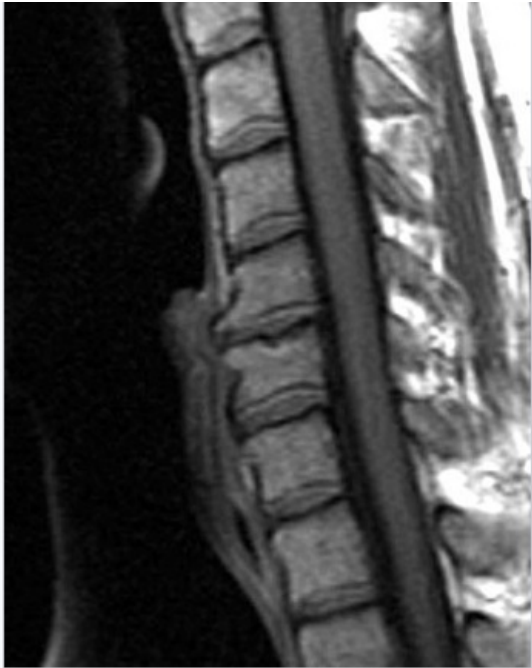

T1 weighted image of sagittal section of cervical spine with disc degeneration, osteophytes and osteoarthritis C₅-C₆


No higher resolution available.

Screen_Shot_2565-05-13_at_19.53.11.png (348 × 494 pixels, file size: 140 KB, MIME type: image/png)

 [Open in Media Viewer](#) 

File history

Click on a date/time to view the file as it appeared at that time.

| | Date/Time | Thumbnail | Dimensions | User | Comment |
|---------|--------------------|---|--------------------|---------------------------|---------|
| current | 18:53, 13 May 2022 |  | 348 × 494 (140 KB) | Pichaya (talk contribs) | |

You cannot overwrite this file.

File usage

The following page uses this file:

- Cervical Spondylosis

Metadata

This file contains additional information, probably added from the digital camera or scanner used to create or digitize it.

If the file has been modified from its original state, some details may not fully reflect the modified file.