File:Luxace pravé kyčle 2.jpg



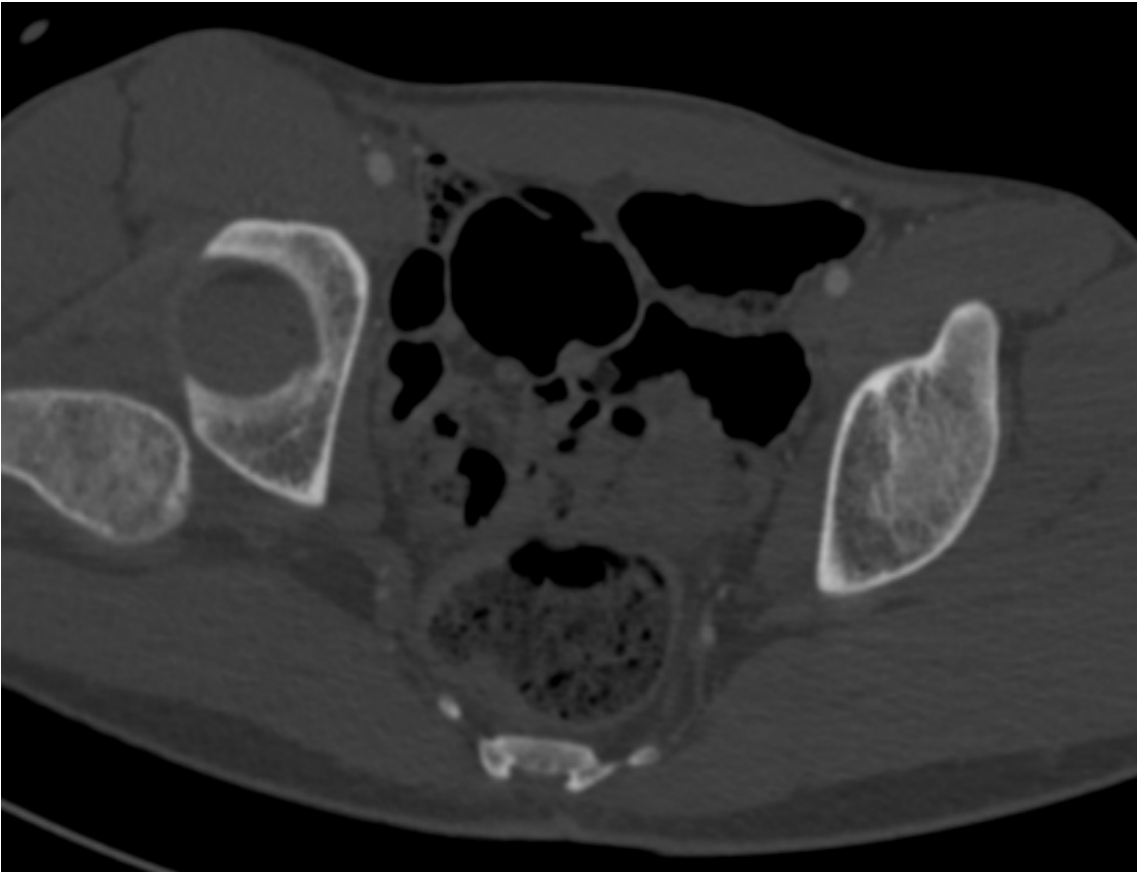

No higher resolution available.

Luxace_pravé_kyčle_2.jpg (739 × 565 pixels, file size: 98 KB, MIME type: image/jpeg)

CT dorsocranial dislocation of the right hip

File history

Click on a date/time to view the file as it appeared at that time.

| | Date/Time | Thumbnail | Dimensions | User | Comment |
|---------|-----------------------------|-----------|-------------------|------------------------------|---------|
| current | 09:28, 11 April 2023 | | 739 × 565 (98 KB) | Erdibeqiri (talk contribs) | |

You cannot overwrite this file.

File usage

The following page uses this file:

- Luxation