

File:Ligace3.JPG



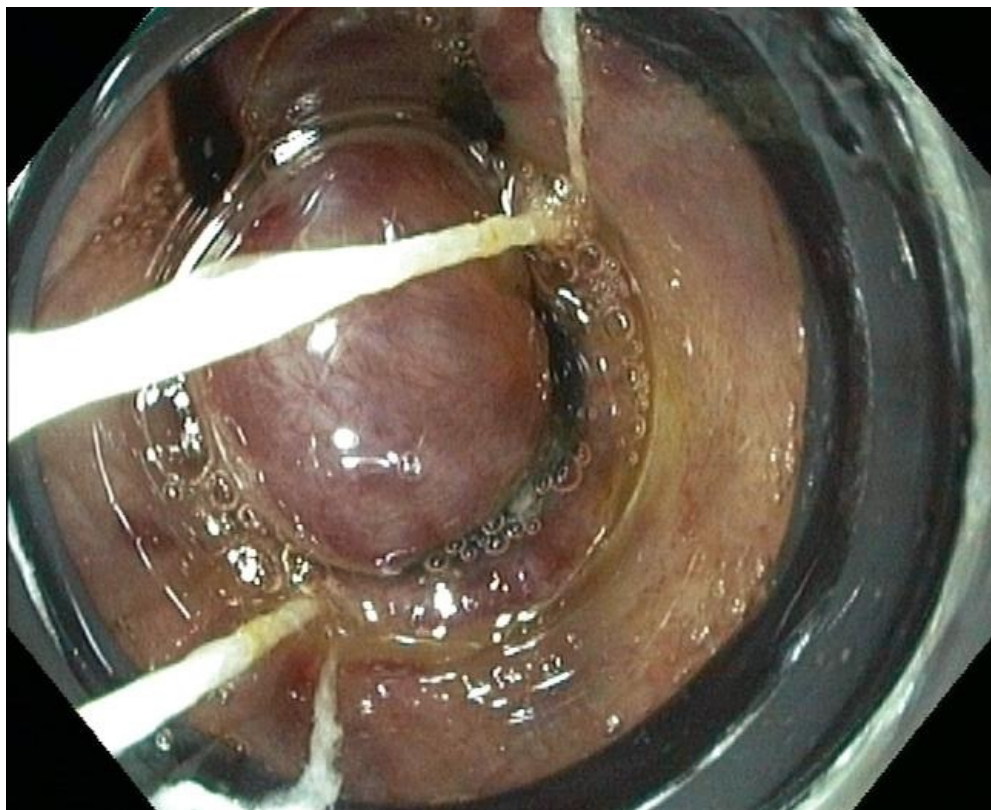

No higher resolution available.

Ligace3.JPG (645 × 524 pixels, file size: 53 KB, MIME type: image/jpeg)

Description

Esophageal varices - ligation

Author

MUDr. Ivana Mikoviny Kajzrlíková (<http://www.kolonoskopie.cz/o-nasem-webu/mudr-ivana-kajzrlikova.aspx>),
kolonoskopie.cz (<http://www.kolonoskopie.cz/>)

Source

<http://www.kolonoskopie.cz/odborne/ligace-jicnovych-varixu.aspx>

Date


2011-09-29

Licensing

Creative Commons Attribution-NonCommercial-NoDerivs 3.0 Czech Republic (<http://creativecommons.org/licenses/by-nc-nd/3.0/cz/deed.en>), Attribution-NonCommercial-NoDerivs 3.0 Unported (CC BY-NC-ND 3.0)

File history

Click on a date/time to view the file as it appeared at that time.

	Date/Time	Thumbnail	Dimensions	User	Comment
current	20:35, 29 September 2011		645 × 524 (53 KB)	Misa R (talk contribs)	{ {File description = Esophageal varices - ligation source = http://www.kolonoskopie.cz/odborne/ligace-jicnovych-varixu.aspx date = 2011-09-29 author = MUDr. Ivana Mikoviny Kajzrlíková, www.kolonoskopie.cz license = { {Process check license}} } } [[Ca

You cannot overwrite this file.

File usage

The following page uses this file:

- Esophageal Varices

Metadata

This file contains additional information, probably added from the digital camera or scanner used to create or digitize it.

If the file has been modified from its original state, some details may not fully reflect the modified file.