File:Hepatiky s játry.PNG



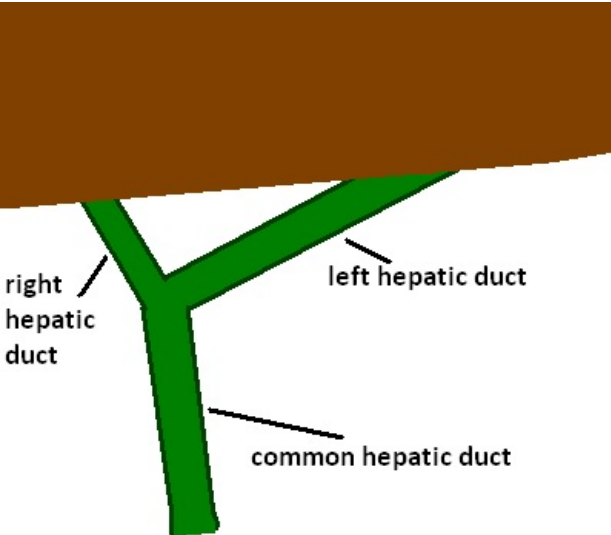

No higher resolution available.

Hepatiky_s_játry.PNG (398 × 446 pixels, file size: 8 KB, MIME type: image/png)

 **Open in Media Viewer**



Description

Hepatic ducts (right, left, common)

Author



Michaela Romerova -- Editorial Board of WikiLectures

Source

Own work

Date

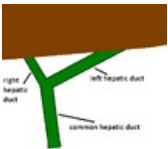
2011-11-01

Licensing

 Creative Commons Attribution 3.0 Czech Republic (<http://creativecommons.org/licenses/by/3.0/cz/deed.en>)

File history

Click on a date/time to view the file as it appeared at that time.

	Date/Time	Thumbnail	Dimensions	User	Comment
current	19:37, 1 November 2011		398 × 446 (8 KB)	Misa R (talk contribs)	<div><div><div></div><div>{{File description = Hepatic ducts (right, left, common) source = {{own work}} date = 2011-11-01 author = ~~~ license = {{cc by 3.0 cz}} }}</div></div><div>Category:Gastroenterology</div><div>Category:pathology</div><div>Category:oncology</div><div>Category:surgery</div><div>[[Category:Ima</div></div>

You cannot overwrite this file.

File usage

The following page uses this file:

- Klatskin Tumor

