

File:Fixation of uterus.png

Fixation of the bladder

Smooth muscles

- 1 **Rectovesicalis** (*musculus rectovesicalis*) – extends from the rectum to the anterior wall of the neck of the urinary bladder
- 2 **Pubovesicalis** (*musculus pubovesicalis*) – extends from the pubic rami to the posterior wall of the neck of the urinary bladder
- 3 **Rectourethralis** (*musculus rectourethralis*) – extends from the rectum to the urethra (only in males)
- 4 **Puboprostaticus** (*musculus puboprostaticus*) – extends from the pubic rami to the prostate

Ligaments

- 5 **Rectovesical ligaments** (*ligamenta rectovesicalia*) – extends from the rectum to the posterior wall of the urinary bladder
- 6 **Pubovesical ligaments** (*ligamenta pubovesicalia*) – extends from the pubic symphysis to the anterior wall of the urinary bladder
- 7 **Vesicouterine ligaments** (*ligamenta vesicouterina*) – extends from the urinary bladder to the uterus (only in females)
- 8 **Puboprostatic ligaments** (*ligamenta puboprostatica*) – extends from the pubic rami to the prostate (only in males)




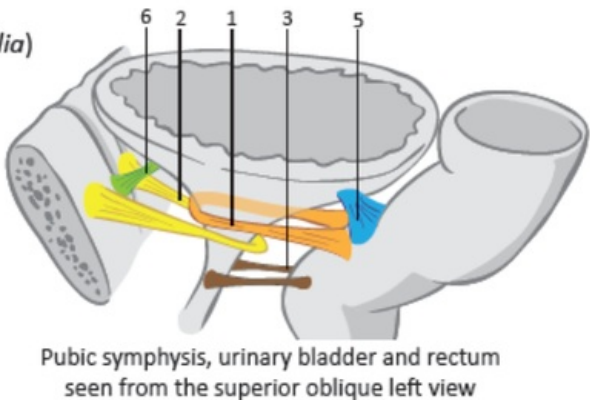

Size of this preview: 800 × 557 pixels.

Original file (928 × 646 pixels, file size: 302 KB, MIME type: image/png)

fixation of uterus

File history

Click on a date/time to view the file as it appeared at that time.

	Date/Time	Thumbnail	Dimensions	User	Comment
current	11:15, 29 March 2024		928 × 646 (302 KB)	Nandini (talk contribs)	

You cannot overwrite this file.

File usage

The following page uses this file:

- Urinary Bladder

Metadata

This file contains additional information, probably added from the digital camera or scanner used to create or digitize it.

If the file has been modified from its original state, some details may not fully reflect the modified file.