File:Dissection of descending aorta.jpeg



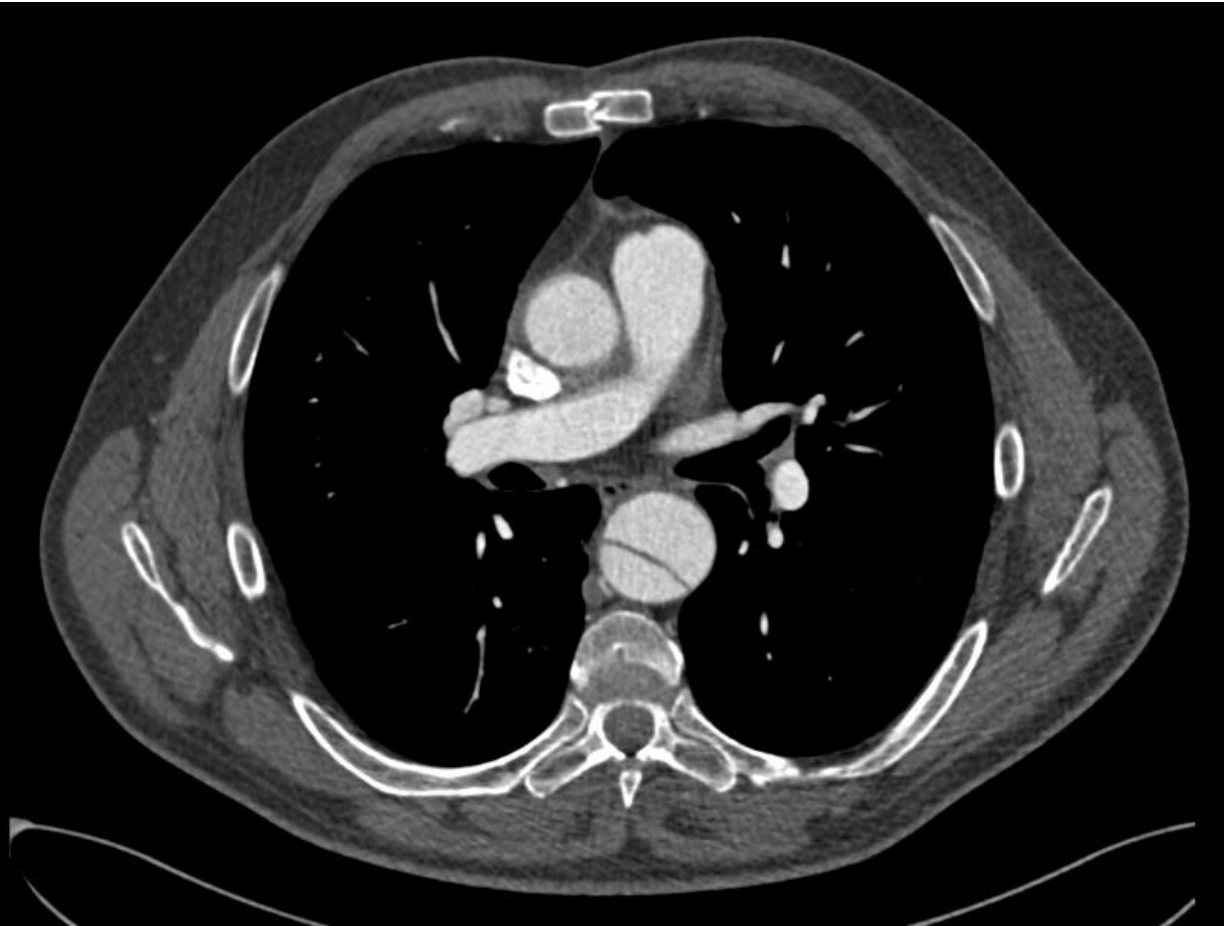

Size of this preview: 796 × 600 pixels.

Original file (1,017 × 766 pixels, file size: 193 KB, MIME type: image/jpeg)

Summary

Description
CT dissection of the descending thoracic aorta

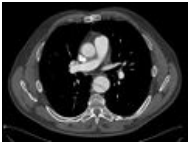
Author
FNHK radiology clinic

Source
FNHK radiology clinic

Date
2012-10-10

File history

Click on a date/time to view the file as it appeared at that time.

	Date/Time	Thumbnail	Dimensions	User	Comment
current	20:19, 1 April 2023		1,017 × 766 (193 KB)	JowelJ (talk contribs)	{{File description = CT dissection of the descending thoracic aorta author = FNHK radiology clinic source = FNHK radiology clinic date = 2012-10-10 }}

You cannot overwrite this file.

File usage

The following file is a duplicate of this file (more details):

- File:Disekce descendntní aorty.jpg

The following page uses this file:

- Dissection of the thoracic aorta