

# File:Cyst after extirpation.jpg



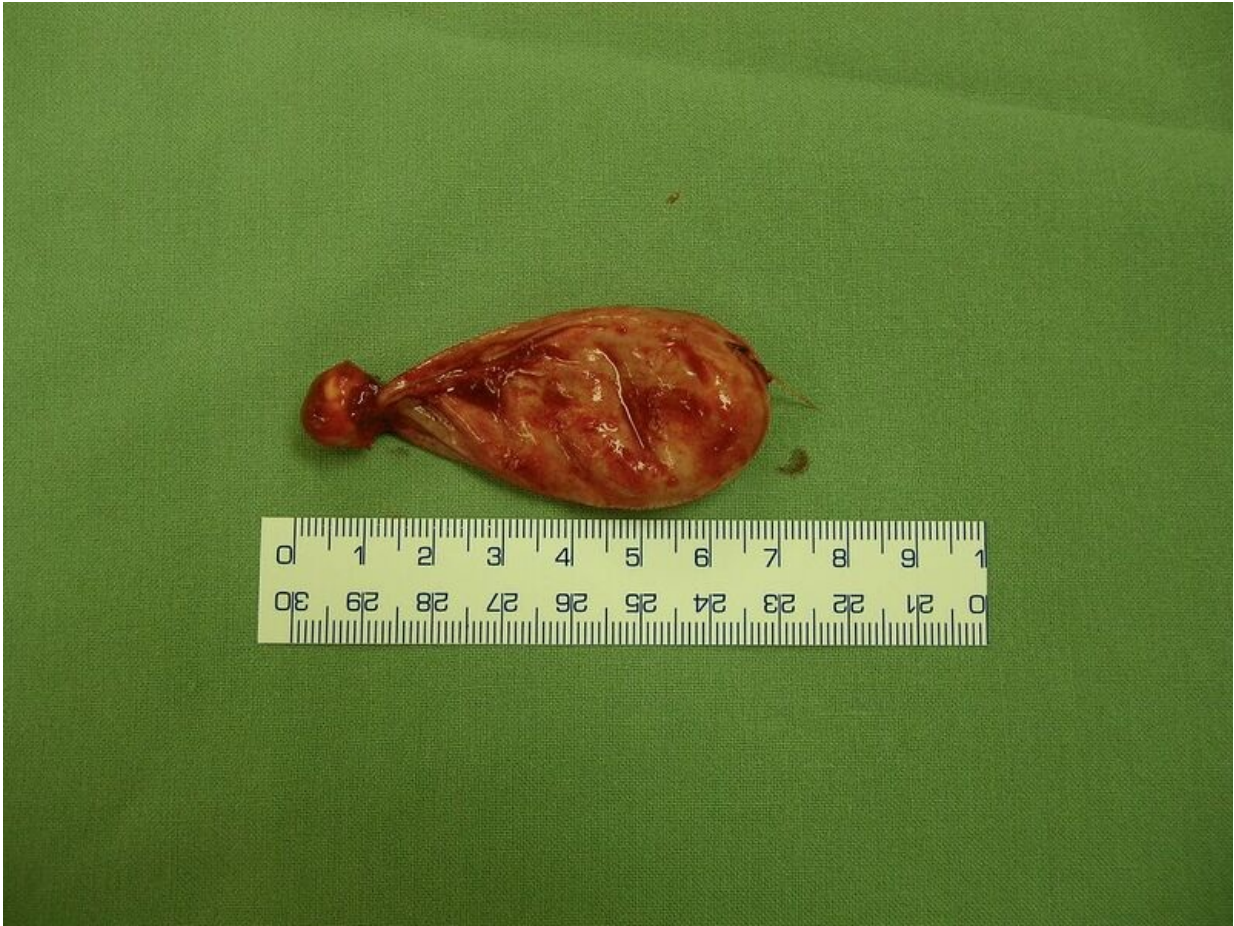

Size of this preview: 800 × 600 pixels.

Original file (1,024 × 768 pixels, file size: 188 KB, MIME type: image/jpeg)

 **Open in Media Viewer**



cyst after extirpation

## File history

Click on a date/time to view the file as it appeared at that time.

	Date/Time	Thumbnail	Dimensions	User	Comment
current	<b>21:47, 22 December 2022</b>		1,024 × 768 (188 KB)	Alen (talk   contribs)	

You cannot overwrite this file.

## File usage

The following page uses this file:

- Follicular cyst of the maxilla and mandible - case report

## Metadata

This file contains additional information, probably added from the digital camera or scanner used to create or digitize it.

If the file has been modified from its original state, some details may not fully reflect the modified file.

