File:Cevycolon.jpg



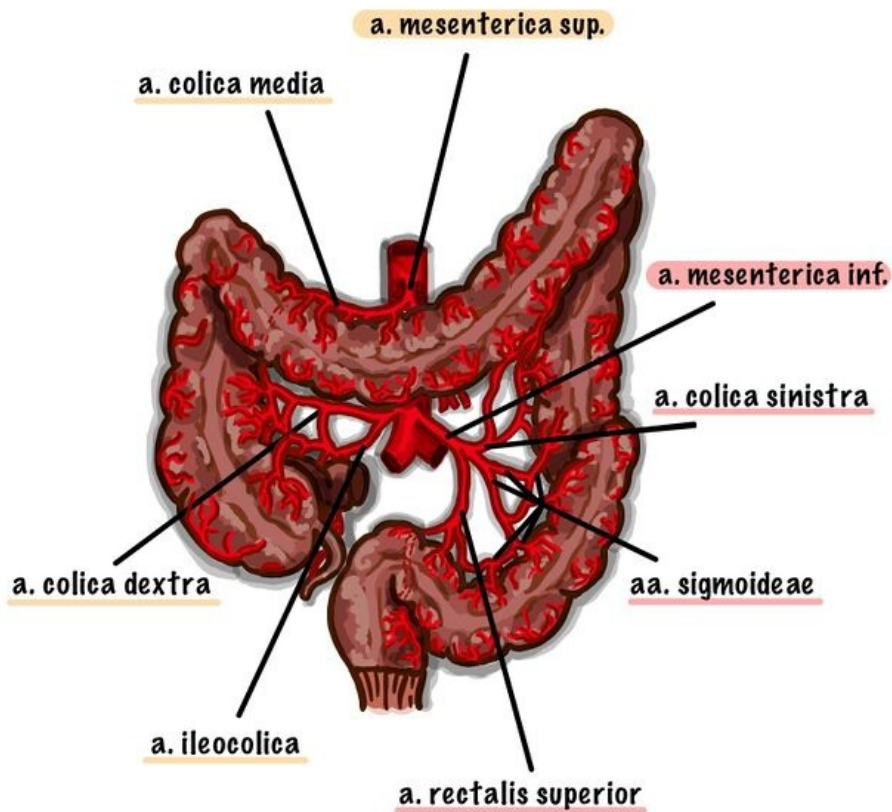

Size of this preview: 643 x 599 pixels.

Original file (1,589 × 1,481 pixels, file size: 300 KB, MIME type: image/jpeg)

Summary

Description

Vascular supply of the large intestine by branches of the aorta abdominalis

Author

Ivana.Padarova

Source


<https://www.wikiskripta.eu/w/Soubor:Cevycolon.jpg>

Date

10.06.2023

File history

Click on a date/time to view the file as it appeared at that time.

	Date/Time	Thumbnail	Dimensions	User	Comment
current	15:59, 10 June 2023		1,589 × 1,481 (300 KB)	S.Filonova (talk contribs)	{ {File description = Vascular supply of the large intestine by branches of the aorta abdominalis author = Ivana.Padarova source = https://www.wikiskripta.eu/w/Soubor:Cevycolon.jpg date = 10.06.2023 } }

You cannot overwrite this file.

File usage

The following page uses this file:

- Abdominal aorta