

# File:Avulsion LL 2years.jpg



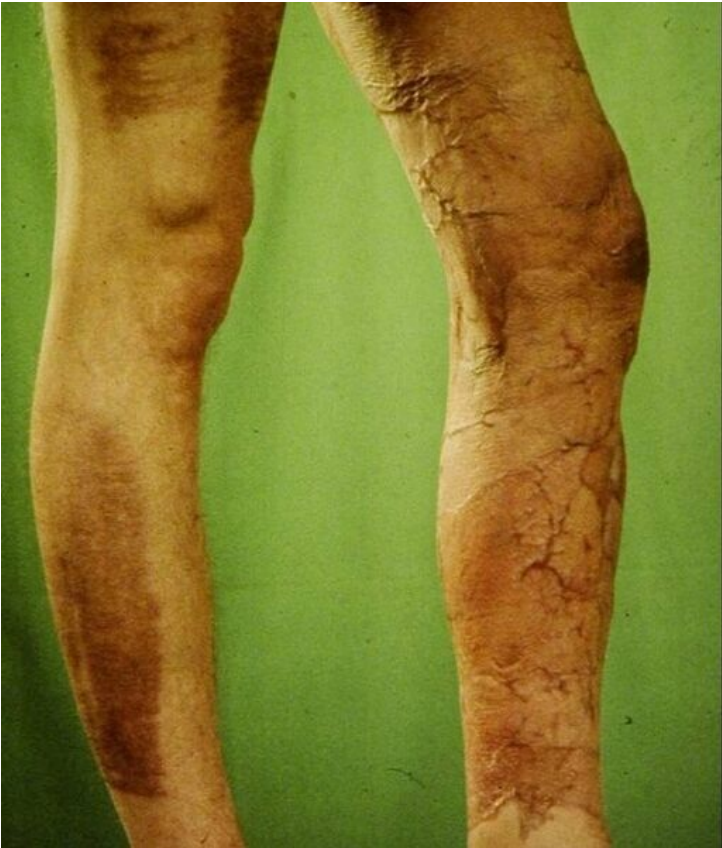

Size of this preview: 512 × 600 pixels.

Original file (583 × 683 pixels, file size: 49 KB, MIME type: image/jpeg)

## Summary

**Description**  
Patient 2 years after avulsion. Subcutaneous fat almost regenerated.

**Author**  
MUDr. Josef Bláha

**Source**  
[https://www.wikiskripta.eu/w/Soubor:Avulze\\_DK\\_2roky.jpg](https://www.wikiskripta.eu/w/Soubor:Avulze_DK_2roky.jpg)

**Date**  
16.12.2022

## File history

Click on a date/time to view the file as it appeared at that time.

	Date/Time	Thumbnail	Dimensions	User	Comment
current	<b>20:03, 16 December 2022</b>		583 × 683 (49 KB)	Terezaj (talk   contribs)	<div><span><span></span></span> {{File  description = Patient 2 years after avulsion. Subcutaneous fat almost regenerated.  author = MUDr. Josef Bláha  source = <a href="https://www.wikiskripta.eu/w/Soubor:Avulze_DK_2roky.jpg">https://www.wikiskripta.eu/w/Soubor:Avulze_DK_2roky.jpg</a>  date = 16.12.2022 }}</div>

You cannot overwrite this file.

## File usage

The following page uses this file:

- Fascial excision