

# File:Aortic dissection (1) Victoria blue-HE.jpg



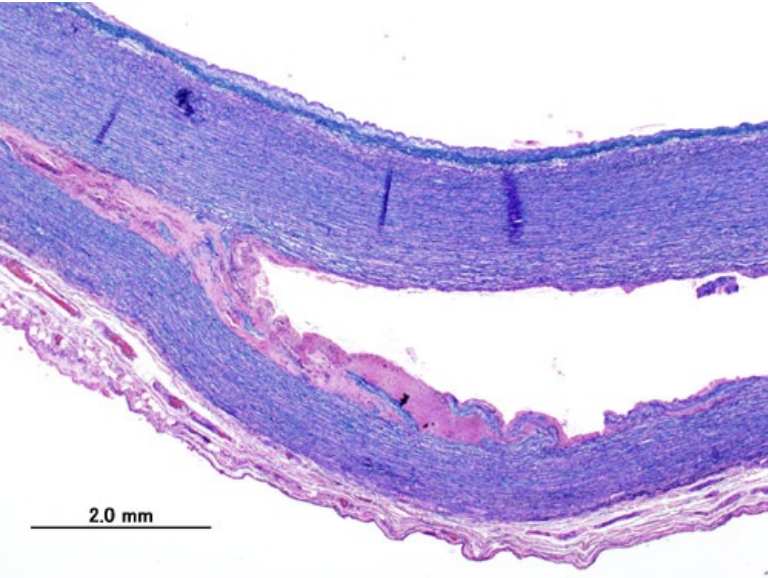

No higher resolution available.

Aortic\_dissection\_(1)\_Victoria\_blue-HE.jpg (500 × 376 pixels, file size: 87 KB, MIME type: image/jpeg)

## Summary

### Description

Write a description here

### Author

Author's name and surname

### Source

Source web address or "own work"

### Date

Date

## File history

Click on a date/time to view the file as it appeared at that time.

	Date/Time	Thumbnail	Dimensions	User	Comment
current	16:07, 27 November 2021		500 × 376 (87 KB)	Aly salam (talk   contribs)	<span><span>{</span><span>{</span>File  description = Write a description here  author = Author's name and surname  source = Source web address or "own work"  date = Date <span>}</span><span>}</span></span>

You cannot overwrite this file.

## File usage

The following file is a duplicate of this file (more details):

- File:Aortic dissection (1) Victoria blue-HE.jpg from Wikimedia Commons

The following 2 pages use this file:

- Dissection of the thoracic aorta
- Thoracic aortic dissection

## Metadata

This file contains additional information, probably added from the digital camera or scanner used to create or digitize it.

If the file has been modified from its original state, some details may not fully reflect the modified file.

Image title	OLYMPUS DIGITAL CAMERA
-------------	------------------------

Camera manufacturer	OLYMPUS OPTICAL CO.,LTD.
Camera model	DP70
Exposure time	1/590 sec (0.0016949152542373)
ISO speed rating	200
Date and time of data generation	2005/12/17 10:16:36