

File:Acute otitis media-exudate arches the membrane laterally.png




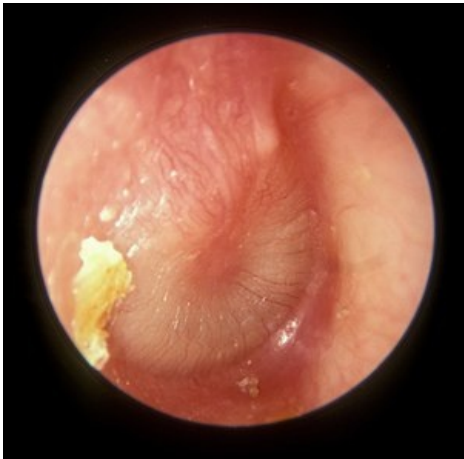

No higher resolution available.

Acute_otitis_media-exudate_arches_the_membrane_laterally.png (300 × 297 pixels, file size: 91 KB, MIME type: image/png)

Acute otitis media-exudate arches the membrane laterally

File history

Click on a date/time to view the file as it appeared at that time.

	Date/Time	Thumbnail	Dimensions	User	Comment
current	18:19, 13 March 2023		300 × 297 (91 KB)	Terkaprosikova (talk contribs)	

You cannot overwrite this file.

File usage

The following 2 pages use this file:

- Acute otitis media
- Classification of otitis media