

File:047ccee2ae3ff9374c5a41ce244fa4 gallery.jpg



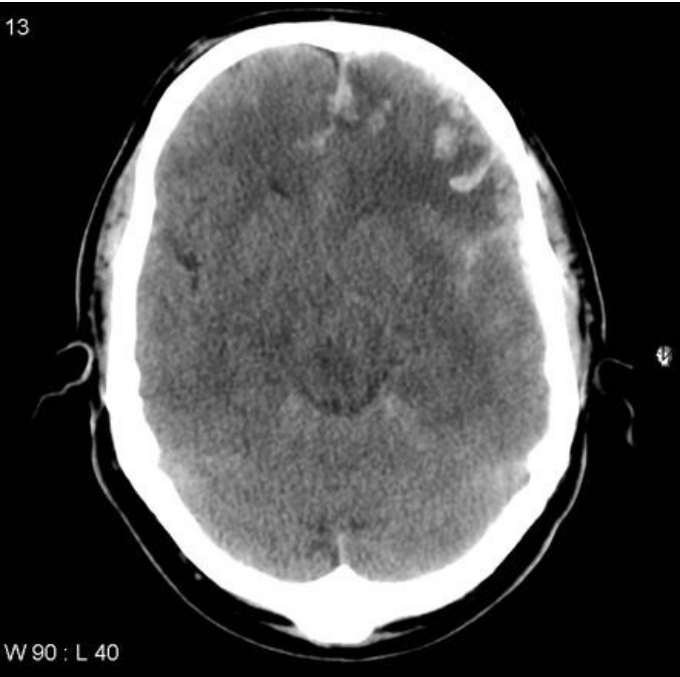

No higher resolution available.

047ccee2ae3ff9374c5a41ce244fa4_gallery.jpg (442 × 439 pixels, file size: 23 KB, MIME type: image/jpeg)

 [Open in Media Viewer](#) 

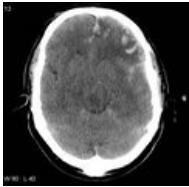
Summary

Please choose
a more precise name |description = CT of Brain Contusion |author = Radiopaedia |source =
for your image.

<https://radiopaedia.org/articles/cerebral-haemorrhagic-contusion> |date = 7/8/2022 }}

File history

Click on a date/time to view the file as it appeared at that time.

| | Date/Time | Thumbnail | Dimensions | User | Comment |
|---------|----------------------|---|-------------------|--------------------------|---|
| current | 13:09, 7 August 2022 |  | 442 × 439 (23 KB) | Saronw (talk contribs) | File:File.jpg description = CT of Brain Contusion author = Radiopaedia source = https://radiopaedia.org/articles/cerebral-haemorrhagic-contusion date = 7/8/2022 }} |

You cannot overwrite this file.

File usage

There are no pages that use this file.

Metadata

This file contains additional information, probably added from the digital camera or scanner used to create or digitize it.

If the file has been modified from its original state, some details may not fully reflect the modified file.