

Filatov's sign

Filatov's sign is an erythema of the face with a circumoral manifestation that usually occurs in scarlet fever.^[1]

References

Related articles

- Scarlet fever
- Angina
- Differential diagnosis of coating angina

Reference

1. ROTTENBERG, Jan. *Diferenciální diagnostika, terapie a komplikace akutních tonzilitid* [online] . In solen.cz. *Jaro a léto v ordinaci a lékárně*. 1. edition. Olomouc : Solen, 2010. 138 pp. pp. 48-57. Available from <www.solen.cz>. ISBN 978-80-87327-32-6



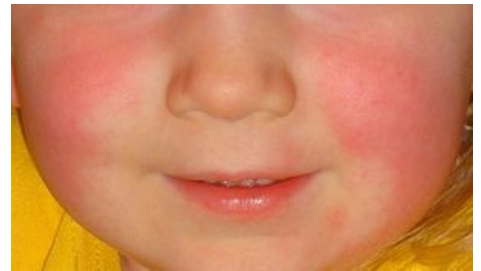

Filatov's sign