

Congenita radioulnaris synostosis

Synostosis radioulnaris congenita belongs to the atrophic congenital defects of the upper limbs.

Definition and clinical picture

- congenital fusion of the proximal end of the radius and ulna, in some types associated with dislocation of the head of the radius
- supination is not possible or severely limited

Therapy

- operative therapy does not have good results, it is not recommended

Links

References

1. KOUDELA, K., et al. *Orthopedics*. 1st edition. Prague: Karolinum, 2004. ISBN 80-246-0654-2 .

Category: Orthopedics Category: Pediatrics Category: Genetics



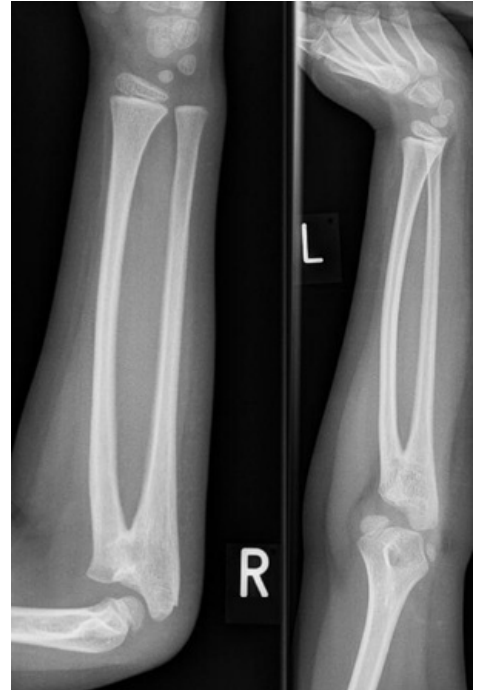

Congenital radioulnar synostosis