

Caput medusae

This article has been translated from WikiSkripta; the **translation** needs to be checked.

This article has been translated from WikiSkripta; the **formatting** needs to be checked.

This article has been translated from WikiSkripta; ready for the **editor's review**.

Template:Heslo

300px|náhled|vpravo|Caput medusae na CT **Caput medusae** or *head of the Medusa*. This term refers to the visible expansion of the venous plexus (bluish drawing) in the area of the abdominal wall around the navel. This condition occurs in association with portal hypertension. The cause is most often liver cirrhosis.



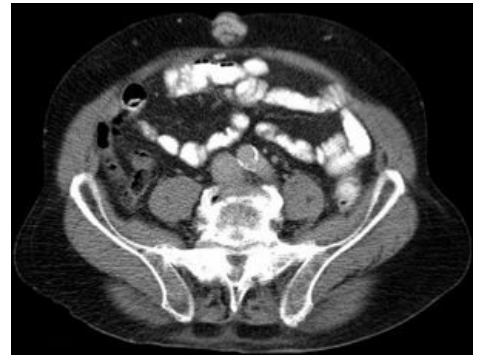

Caput medusae in CT

Links

related articles

- Liver cirrhosis
- Examination of the abdomen

Resources

- JIŘÍ, Štefánek. Caput Medusae. *Medicína, nemoci, studium na 1. LF UK* [online]. [cit. 2019-01-09]. Dostupné z: <https://www.stefajir.cz/?q=caput-medusae>
- Caput Medusae. *Velký lékařský slovník* [online]. [cit. 2019-01-09]. Dostupné z: <http://lekarske.slovniky.cz/pojem/caput-medusae>

Kategorie:Interní propedeutika Kategorie:Vnitřní lékařství Kategorie:Anatomie