Appendix (HE)

Appendix, HE 1,3x



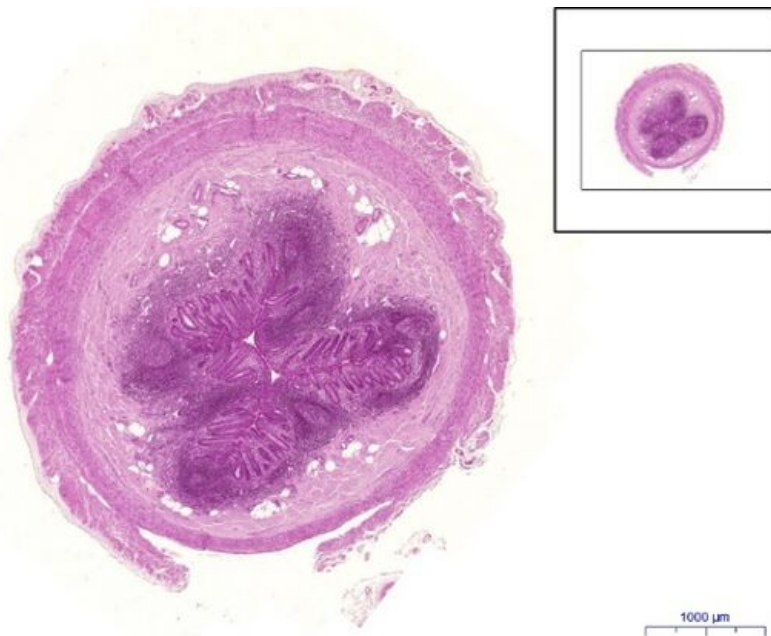

Appendix:

Appendix, HE 5x



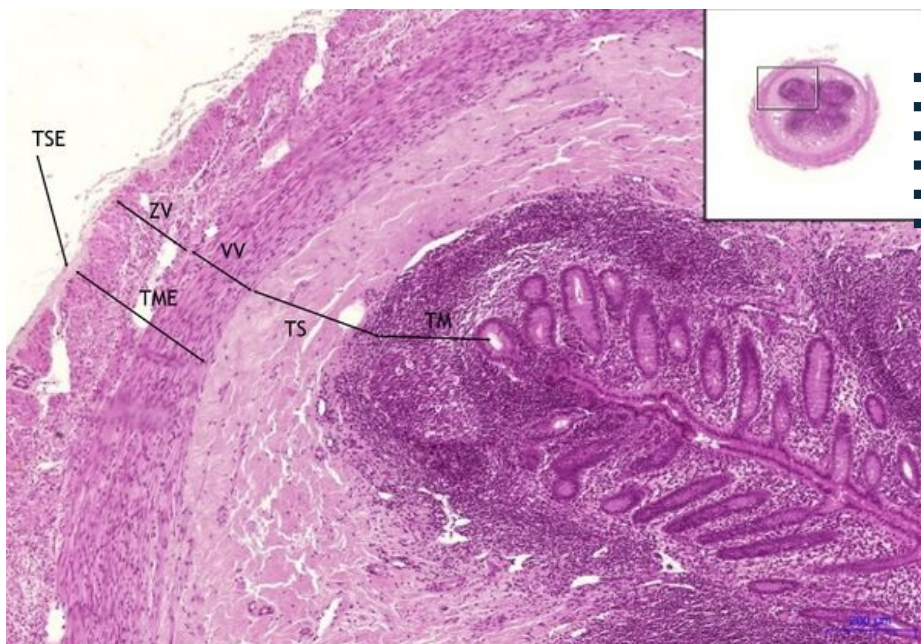

Appendix:

- 1) **TM** - tunica mucosa
- 2) **TS** - tunica submucosa
- 3) **TME** - tunica muscularis externa
- a) **VV** - inner circular layer
- b) **ZV** - outer longitudinal layer
- 4) **TSE** - tunica serosa

Appendix, HE 10x

Appendix:

- 1) **TM** - tunica mucosa
- a) **PB** - goblet cell
- b) **LF** - lymph folliculi
- 2) **TS** - tunica submucosa
- 3) **TME** - tunica muscularis externa
- a) **VV** - inner circular layer
- b) **ZV** - outer longitudinal layer
- 4) **TSE** - tunica serosa



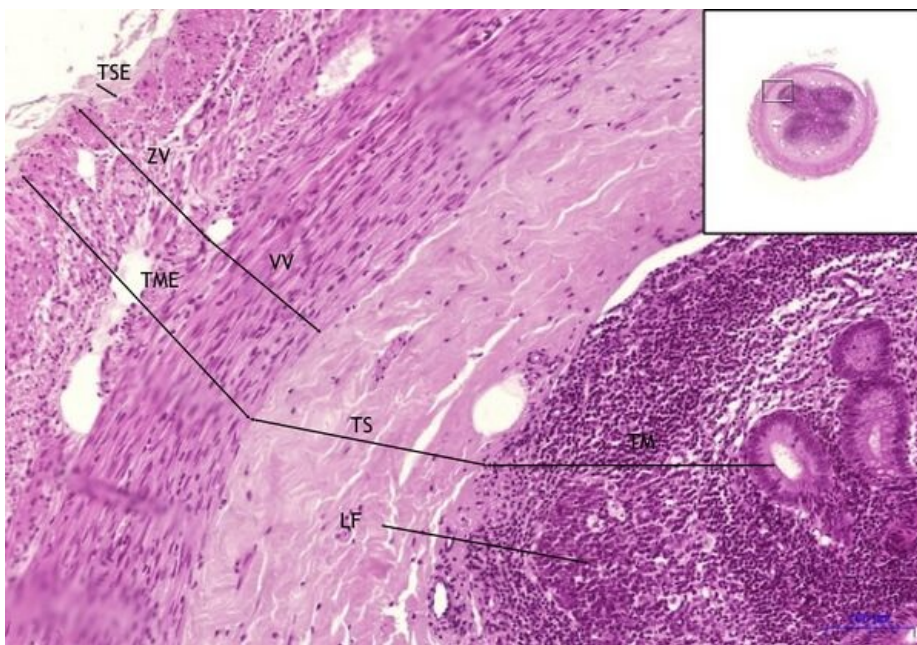

Appendix, HE 20x



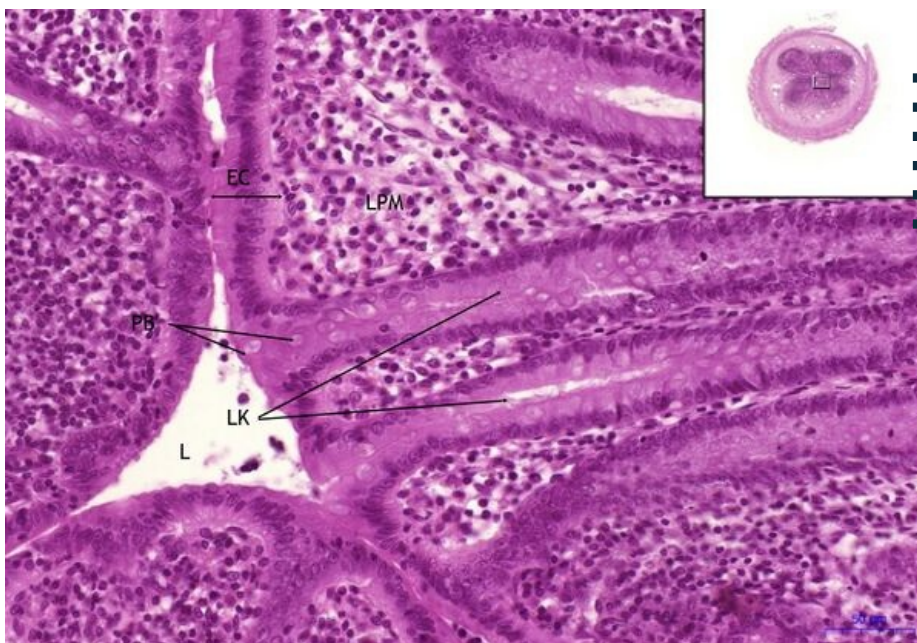

Appendix:

- 1) **TM** - tunica mucosa
- a) **EC** - simple columnar epithelium
- b) **LPM** - lamina propria mucosae
- c) **LK** - crypts of Lieberkühn
- d) **PB** - goblet cell
- e) **L** - lumen

Navigation

Navigace: Zaživací systém / Digestive tract

← Preparation Z16 | List of preparations | Preparation Z18 →