

# (Posterior) Cross Bite

**English:** *Posterior cross bite*



In this anomaly the buccal cusps of the upper molars lie in the opposing central fossa of the mandibular molars (in physiological conditions the **palatal cusps** of the upper molars lie in the opposing central fossa).

## Links

### Related articles

- Classification of Orthodontic Anomalies

## Bibliography



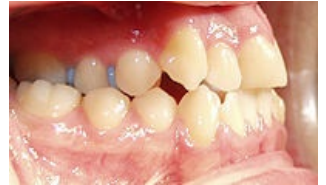

Posterior Cross Bite