

Portal Hypertension

The venous **blood pressure 10 mm Hg and higher in portal vein** is classified as portal hypertension (normal pressure in vena portae is 5–10 mm Hg). The portal hypertension (PH) is one of the most important liver cirrhosis complications. Is presented in more than 60% of patients with liver cirrhosis^[1]. Its consequences are esophageal varices and splenomegaly.

Pathophysiology

The vascular resistance in normal healthy liver (in liver sinusoids) is minimal. Then the normal pressure in portal vein is high enough to hold liver functional circulation. If the vascular resistance gets higher, the pressure in portal vein must go higher to keep the circulation. Reasons of higher vascular resistance can be:

- **presinusoidal** – typically portal vein thrombosis;
- **sinusoidal** – liver parenchym diseases, especially liver cirrhosis, liver fibrosis (Wilson's disease, hemochromatosis);
- **postsinusoidal** – hepatic veins thrombosis (Budd-Chiari syndrome) or inferior vena cava thrombosis.

The sinusoidal resistance is the most often.^[1]

Pathological consequences

Splenomegaly

Splenomegaly in PH is caused by higher blood pressure in lienal vein. If the progress of PH is rapid, it can even cause intraabdominal bleeding (rupture of spleen), but it is quite infrequent.

Esophageal varices

There are junctions between portal vein and superior vena cava (portocaval anastomoses between gastric veins and esophageal veins). The esophageal veins are localized in esophageal submucosa. If the high blood pressure in portal vein expands here (the vascular resistance is lower than in liver), the consequence are esophageal varices, which are dangerous because of possible bleeding. Esophageal varices bleeding is quite often complication in patients with liver cirrhosis (30–60% of them)^[2].

 For more information see *Esophageal varices*.

Ascites

Ascites is accumulation of noninflammatory fluid in peritoneal cavity. Formation of ascites is based on sodium retention and vascular resistance in liver. The fluid with albumin gets from liver sinusoids to interstitial space in liver because of higher portal pressure. The liver lymphatic veins can drain away just a part of this fluid. The rest of this fluid gets out the liver to peritoneal cavity like ascites.^[2]

 For more information see *Ascites*.

Blood congestion in gut

Blood congestion in portal vein expands to vena lienalis and intestinal veins (via mesenteric vein). The consequence is mucosal hyperemia of small intestine, which can cause **malabsorption**.

Hypercirculation

Hypercirculation is caused by opened portocaval anastomoses. The vascular resistance here is lower than the vascular resistance in liver. It causes, that these junctions are not only open, but even the blood flow here can be pretty high. The portal blood (with substances obtained in small intestine) can "flow round the liver" to superior or inferior vena cava. The blood circulation is more rapid than it should be (it is hypercirculation).

Hepatic encephalopathy



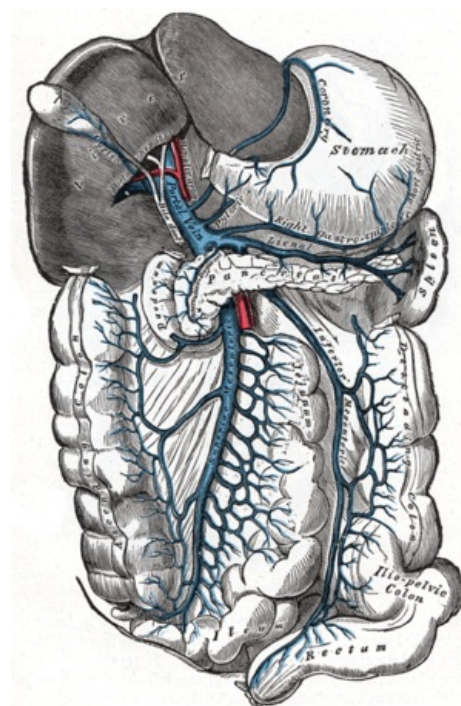

Portal vein synthopy.

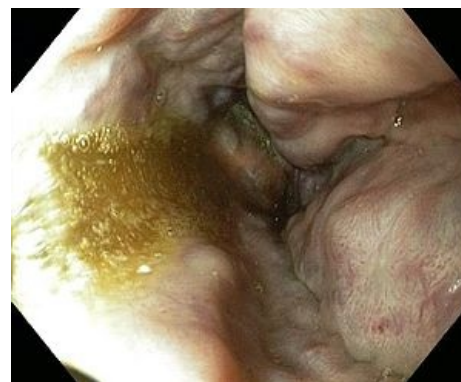

Esophageal varices.

Hepatic encephalopathy is multifactorial neuropsychiatric syndrome. It is probably caused by decreased liver metabolism (cirrhosis...) and hypercirculation (a part of the portal blood flows round the liver via portocaval anastomoses). Then the blood in system circulation contains higher level of toxins (from gut) and ammonia (produced by bacteria in gut).^[2] This encephalopathy is characterized by disturbances in consciousness and behavior, personality changes and neurological symptomatology (flapping tremor)^[1].

Diagnostic

- **physical examination:** *caput medusae* - dilated subcutaneous veins of abdomen, palmar erythema,
- **USG:** splenomegalia, hepatic venous pressure gradient (HVPG, normal is 3–4 mm Hg), ascites,
- **gastroscopy:** esophageal varices and their bleeding,
- **lab:** elevated liver markers (ALT, AST), koagulopathy (INR > 1,5), decrease of albumin,
- **hematology:** decrease in platelets (because of splenomegalia).



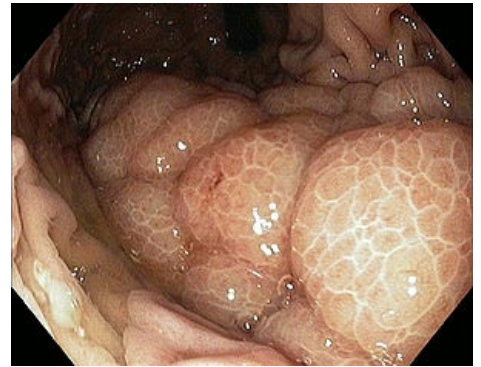

Gastric varices in patient with presinusoidal portal hypertension (left portal vein thrombosis).

Therapy

Therapy includes therapy of PH itself and therapy of complication (esophageal varices and its bleeding, encephalopathy, ascites...), therapy of liver cirrhosis, liver transplantation.

Pharmacotherapy

Nonselective β -blockers with ISA like propranolol or nadolol - effects:

1. vasoconstriction in splanchnic arterial circulation;
2. vasoconstriction in portal venous system;
3. decrease of cardiac output.^[1]

Optimal heart rate decrease is 25% of heart rate or heart rate 55/min^[2].

TIPS

Transjugular intrahepatic porosystemic shunt is arteficial junction between portal vein and inferior vena cava. This shunt is introduced via vena jugularis interna. This methode should be used in patients with **complicated pharmacoresistant portal hypertension** (often esophageal varices bleeding).^[2] This percutaneous methode replaced surgical shunt.



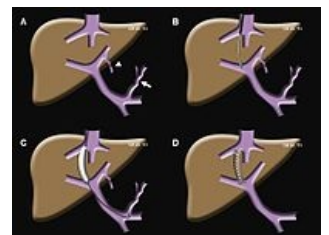

TIPS.

Links

Related articles

- Cirrhosis
- Esophageal Varices
- Ascites

External links

- Gastric varices – images (<http://www.kolonoskopie.cz/zajimave-nalezy/gastroskopie-enteroskopie/zaludecni-va-rixy.aspx>)

References

1. KASPER, Dennis L – FAUCI, Anthony S – LONGO, Dan L, et al. *Harrison's principles of Internal Medicine*. 16th edition. New York : McGraw-Hill Companies, Inc, 2005. 2607 pp. pp. 1892-1896. ISBN 0-07-139140-1.
2. ČEŠKA, Richard, et al. *Interna*. 1. edition. Prague : Triton, 2010. 855 pp. pp. 433-435. ISBN 978-80-7387-423-0.