

Musculus flexor digitorum profundus

Beginning: front face of hum.

Tendon: base of distal article of 2nd-5th toe.

Innervation:

- *nervus medianus*: 2nd and 3rd fingers;
- *nervus ulnaris*: 4th and 5th fingers.

Function: flexion of distal interphalangeal joints.

References

- ČIHÁK, Radomír. *Anatomie 1*. 2. vydání. Praha : Grada, 2001. 497 s. ISBN 80-7169-970-5.



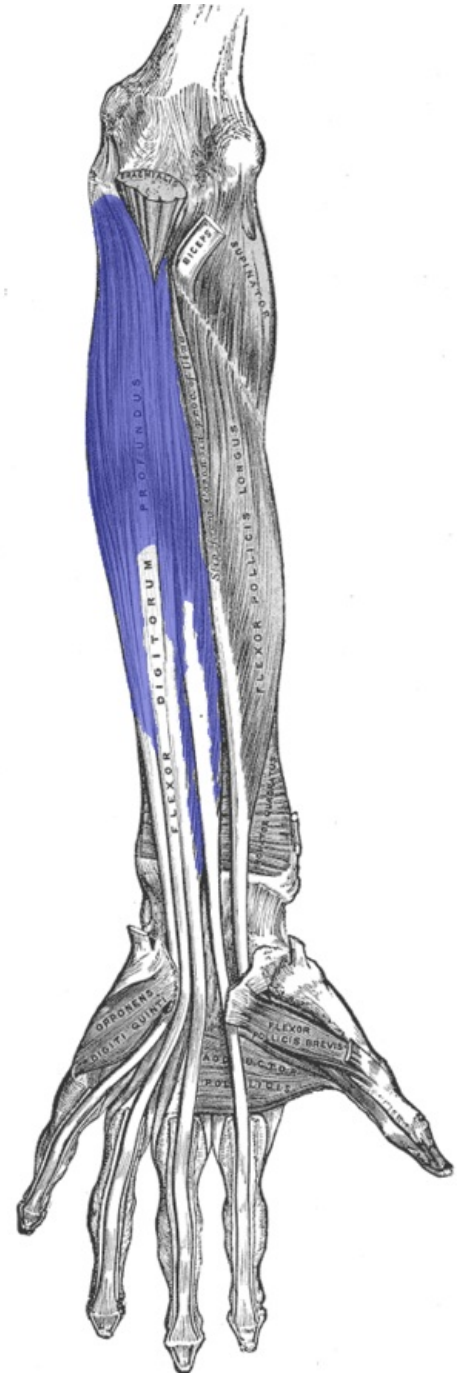

Musculus flexor digitorum profundus.