

Musculus extensor carpi ulnaris

Beginning:

- *caput humerale* - *epicondylus lateralis humeri*
- *caput ulnare* - dorsal surface of the ulna

Tendon: base of the 5th metacarpal.

Innervation: *nervus radialis (ramus profundus)*.

Function:

- Extension of the wrist;
- ulnar duction of the wrist together with *m. flexor carpi ulnaris*.

References

- ČIHÁK, Radomír. *Anatomie 1*. 2. vydání. Praha : Grada, 2001. 497 s. ISBN 80-7169-970-5.



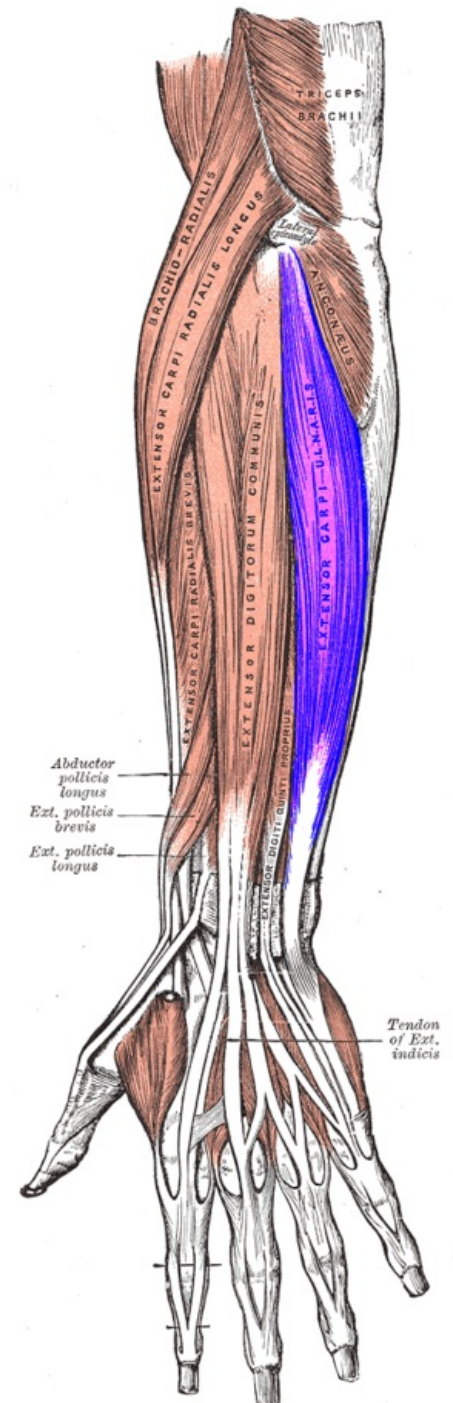

Posterior surface of the forearm. Superficial muscles. Extensor carpi ulnaris muscle is labeled in purple.