File:Uterine leiomyoma leiomyom delohy 20x.jpg



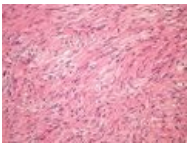
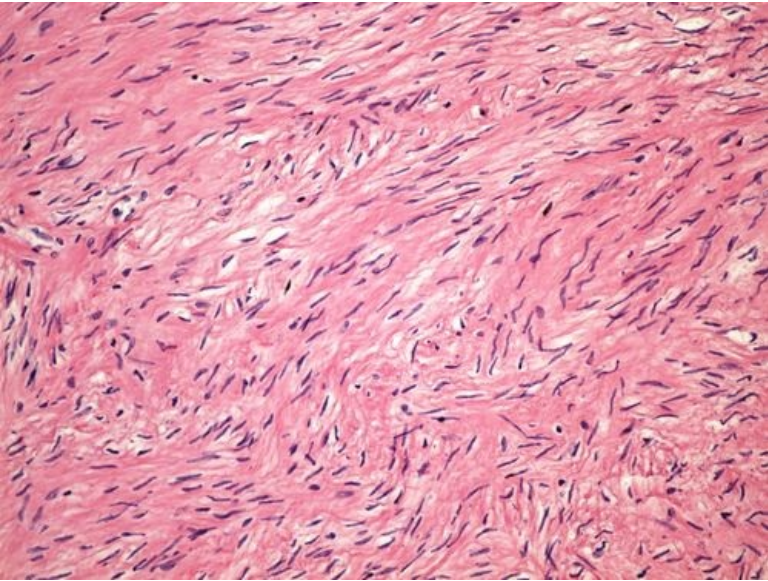

No higher resolution available.

Uterine_leiomyoma_leiomyom_delohy_20x.jpg (500 × 375 pixels, file size: 61 KB, MIME type: image/jpeg)

Uterine leiomyoma leiomyom delohy 20x

File history

Click on a date/time to view the file as it appeared at that time.

| | Date/Time | Thumbnail | Dimensions | User | Comment |
|---------|--------------------|---|-------------------|--------------------------------|---------|
| current | 13:57, 15 May 2023 |  | 500 × 375 (61 KB) | Olya.ivanova (talk contribs) | |

You cannot overwrite this file.

File usage

The following 3 pages use this file:

- Module GFPP - Practice no. 10
- Module General basics of pathology and pathophysiology - Overview of preparations
- OZPP module - Practicum No. 10

Metadata

This file contains additional information, probably added from the digital camera or scanner used to create or digitize it.

If the file has been modified from its original state, some details may not fully reflect the modified file.