# File:Urothelial papillary carcinoma highly differentiated (urinary bladder)H&E magn 200x.jpg



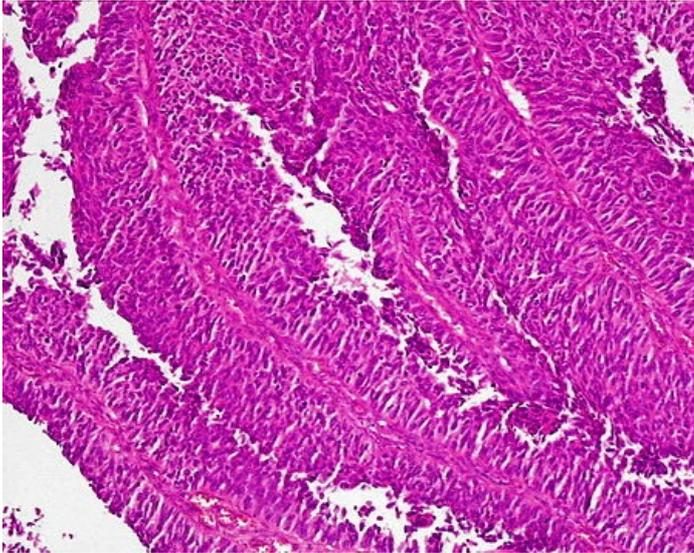

No higher resolution available.

Urothelial\_papillary\_carcinoma\_highly\_differentiated\_(urinary\_bladder)H&E\_magn\_200x.jpg (450 × 360 pixels, file size: 91 KB, MIME type: image/jpeg)

Highly differentiated urothelial carcinoma

## File history

Click on a date/time to view the file as it appeared at that time.

	Date/Time	Thumbnail	Dimensions	User	Comment
current	<b>21:39, 17 February 2022</b>		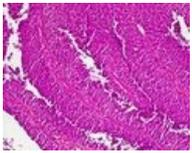 450 × 360 (91 KB)	StruharovaMarta (talk   contribs)	

You cannot overwrite this file.

## File usage

The following 3 pages use this file:

- Bladder Cancer
- Bladder carcinoma
- Cancer of the bladder

## Metadata

This file contains additional information, probably added from the digital camera or scanner used to create or digitize it.

If the file has been modified from its original state, some details may not fully reflect the modified file.