File:Caseous necrosis lung caseous necrosis lung 4x.jpg



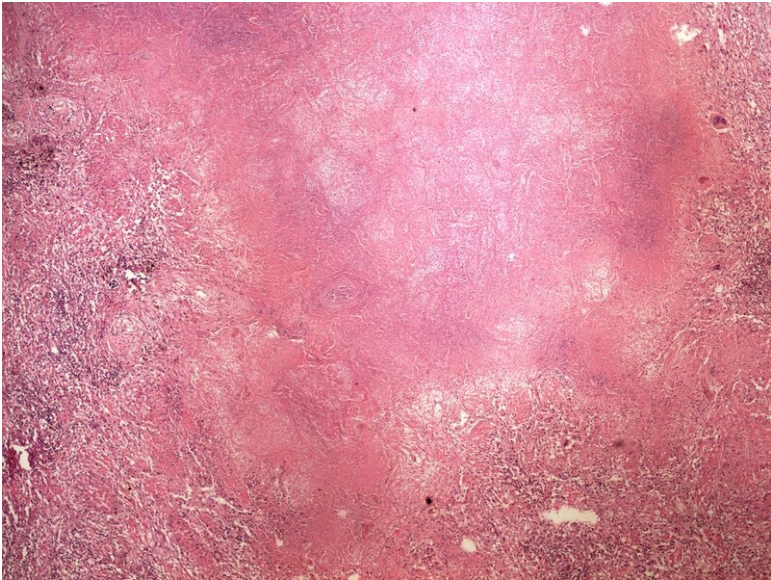

Size of this preview: 800 × 600 pixels.

Original file (2,560 × 1,920 pixels, file size: 3.71 MB, MIME type: image/jpeg)

 [Open in Media Viewer](#) 

Summary

Summary




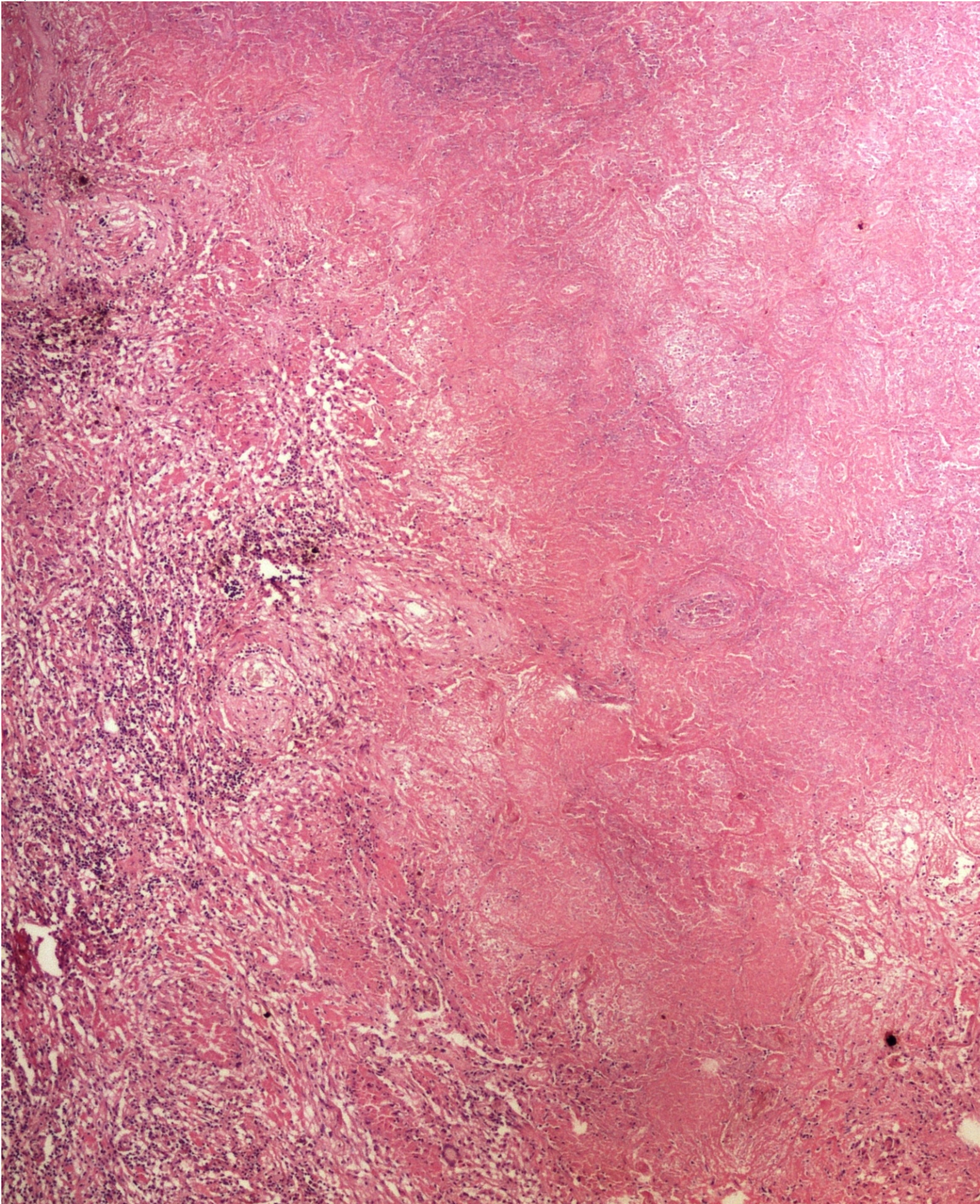

Licensing

Licensing

File history

Click on a date/time to view the file as it appeared at that time.

	Date/Time	Thumbnail	Dimensions	User	Comment
current	07:19, 21 May 2023		2,560 × 1,920 (3.71 MB)	Rynard (talk contribs)	{ {File:Caseous necrosis lung caseous necrosis lung 4x.jpg description = Write a description here author = Patologie3LF source = https://www.wikiskripta.eu/w/Soubor:Caseous_necrosis_lung_kaseozni_nekroza_plice_4x.jpg date = 20/05/2023 } }

You cannot overwrite this file.

File usage

The following 2 pages use this file:

- Module General basics of pathology and pathophysiology - Overview of preparations
- File:Caseous necrosis lung caseous necrosis lung 4x.jpg

Metadata

This file contains additional information, probably added from the digital camera or scanner used to create or digitize it.

If the file has been modified from its original state, some details may not fully reflect the modified file.