# File:CT image of a GIST tumor in the gastric cardia.jpg



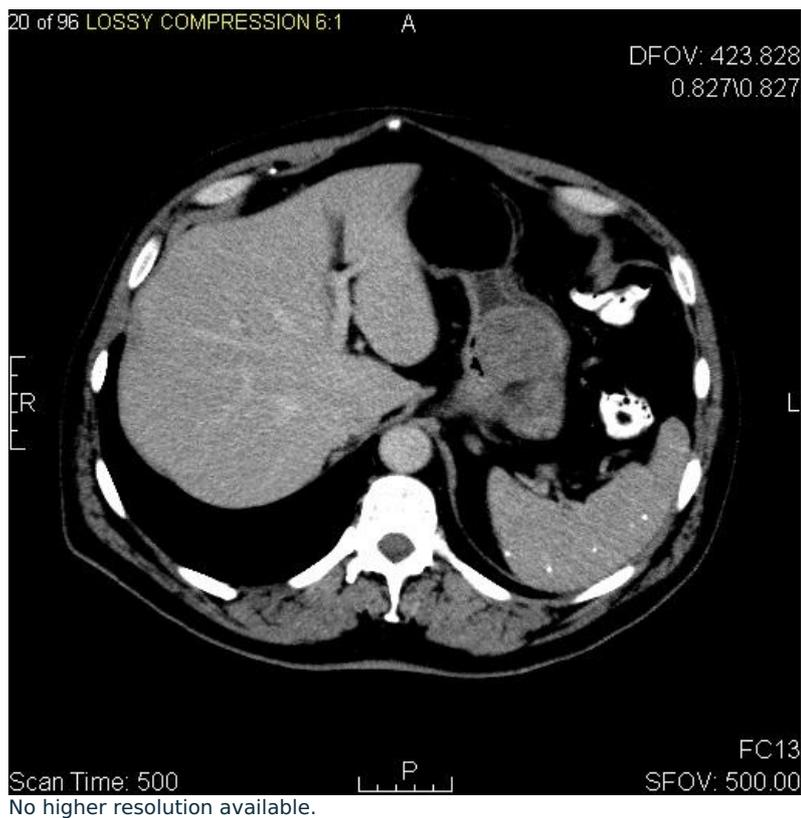

CT\_image\_of\_a\_GIST\_tumor\_in\_the\_gastric\_cardia.jpg (512 × 512 pixels, file size: 106 KB, MIME type: image/jpeg)

## Summary

### Description

Write a description here

### Author

Author's name and surname

### Source

Source web address or "own work"

### Date

Date

## File history

Click on a date/time to view the file as it appeared at that time.

	Date/Time	Thumbnail	Dimensions	User	Comment
current	<b>23:49, 29 November 2021</b>		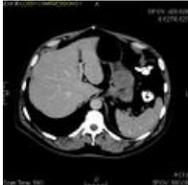 512 × 512 (106 KB)	Aly salam (talk   contribs)	{{File  description = Write a description here  author = Author's name and surname  source = Source web address or "own work"  date = Date }}

You cannot overwrite this file.

## File usage

The following file is a duplicate of this file (more details):

- File:CT image of a GIST tumor in the gastric cardia.jpg from Wikimedia Commons

The following 3 pages use this file:

- Gastrointestinal stromal tumor
- Gastrointestinal stromal tumor/PGS
- Gastrointestinal stromal tumor / PGS

## **Metadata**

This file contains additional information, probably added from the digital camera or scanner used to create or digitize it.

If the file has been modified from its original state, some details may not fully reflect the modified file.