Ductus deferens (SFLT)



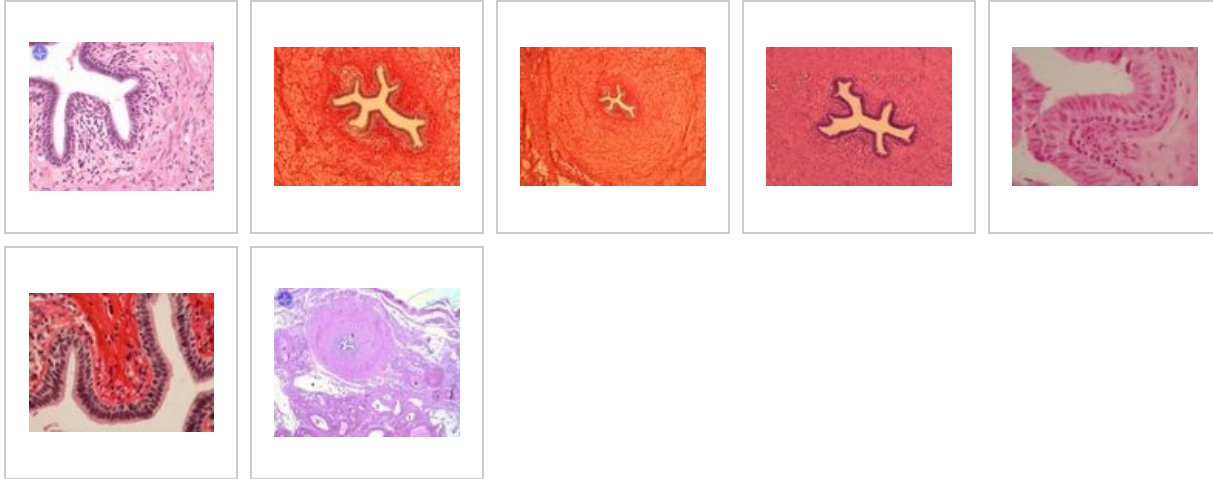

Male reproductive system

- Testis (SFLT)
- Funiculus spermaticus (SFLT)
- Ductus deferens (SFLT)
- Seminal vesicles (SFLT)

Odkazy

- Histological atlas (3. LF UK)