

Clinodactyly

This is a symptom in which there is a malformation of the middle joint of the finger, it has a wedge-shaped shape and is directed to the side. It can occur together with brachydactyly. It appears, for example, in diseases such as Down syndrome, Silver-Russell syndrome or Triple X syndrome (Superfemale).

Links

Source

- VOKURKA, Martin – HUGO, Jan. *Velký lékařský slovník* [online] . 8. edition. Maxdorf, 2009. Available from <<http://lekarske.slovniky.cz/pojem/klinodaktylie>>. ISBN 978-80-7345-166-0.

External links

- Klinodaktylie z pohledu internisty (<http://www.kacaras.eu/fotoalbum/syndaktylie/klinodaktylie.html/>)



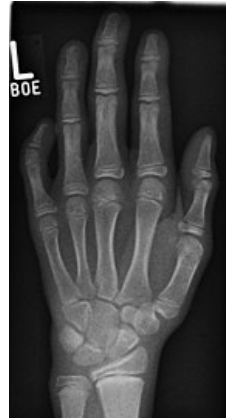

Clinodactyly on the little finger