## Adrenal gland (image)



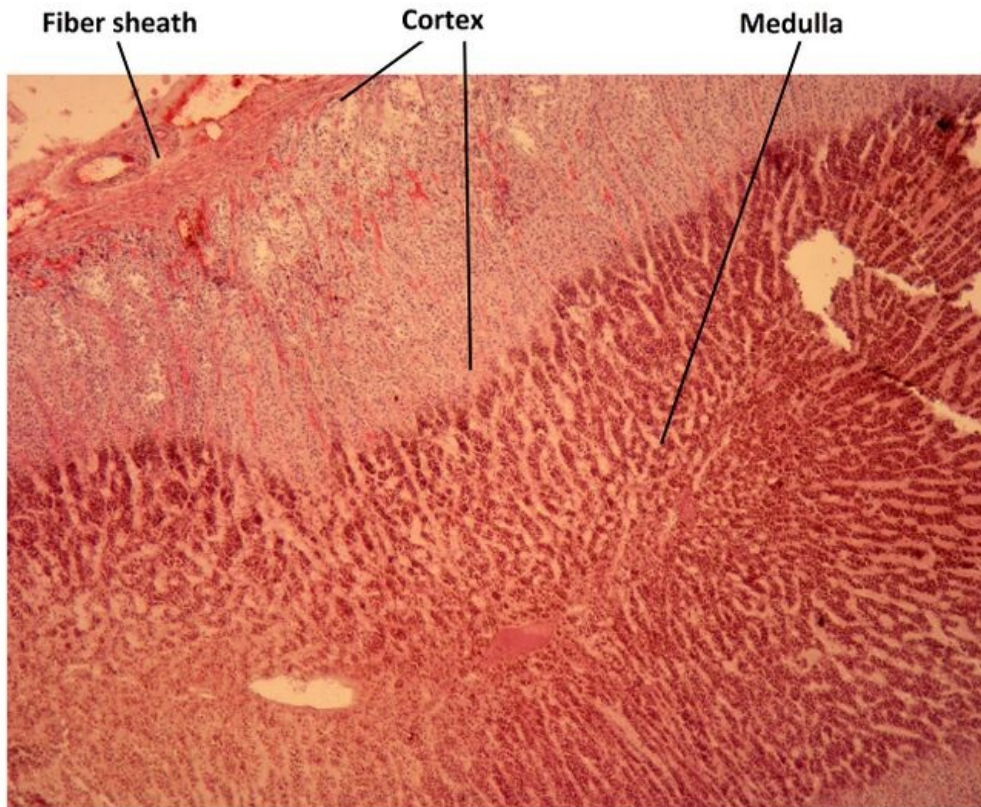

**Adrenal gland (glandula suprarenalis) - H&E stain**

Cortex and medulla of the adrenal gland